Серозные оболочки тела человека

2017

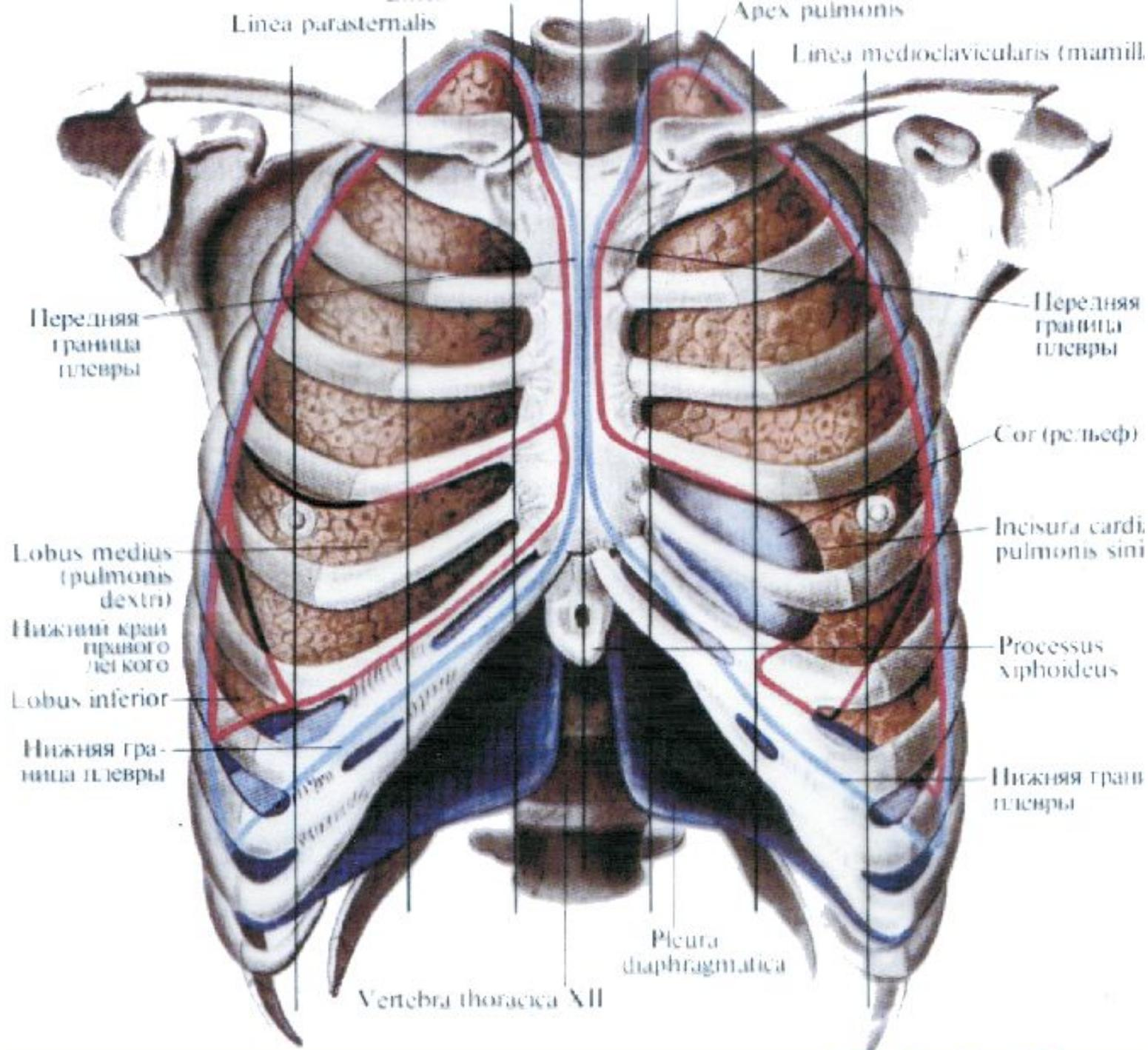

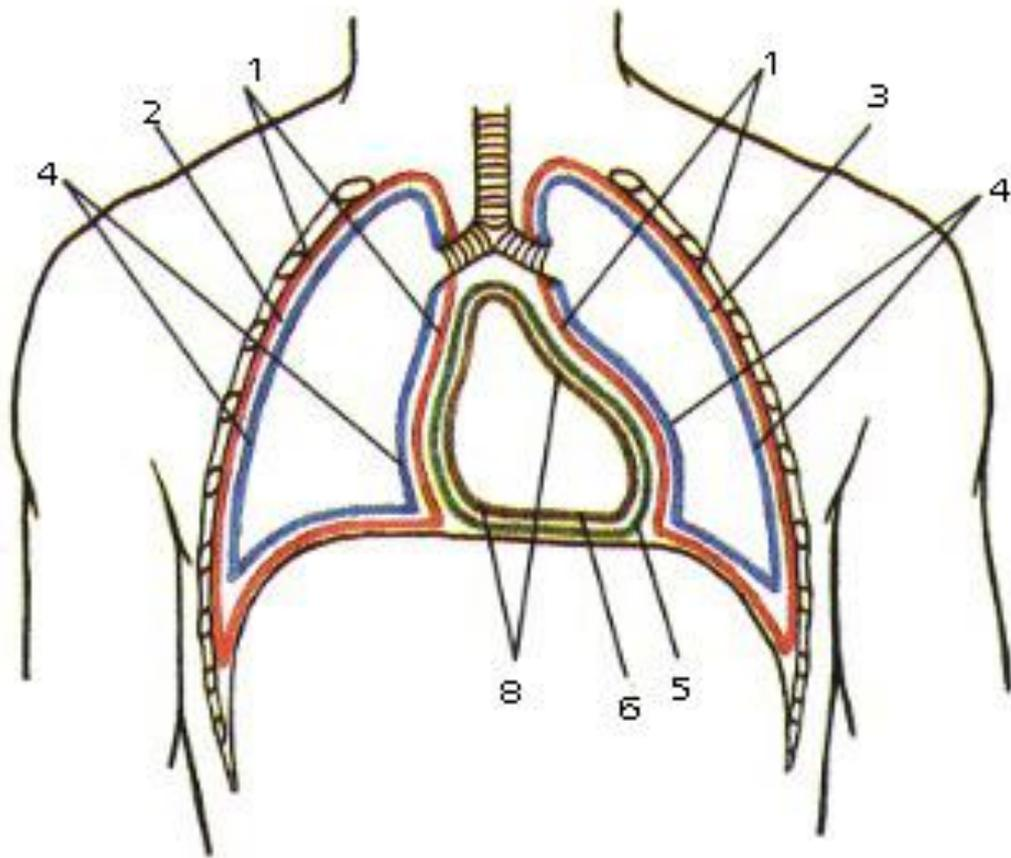

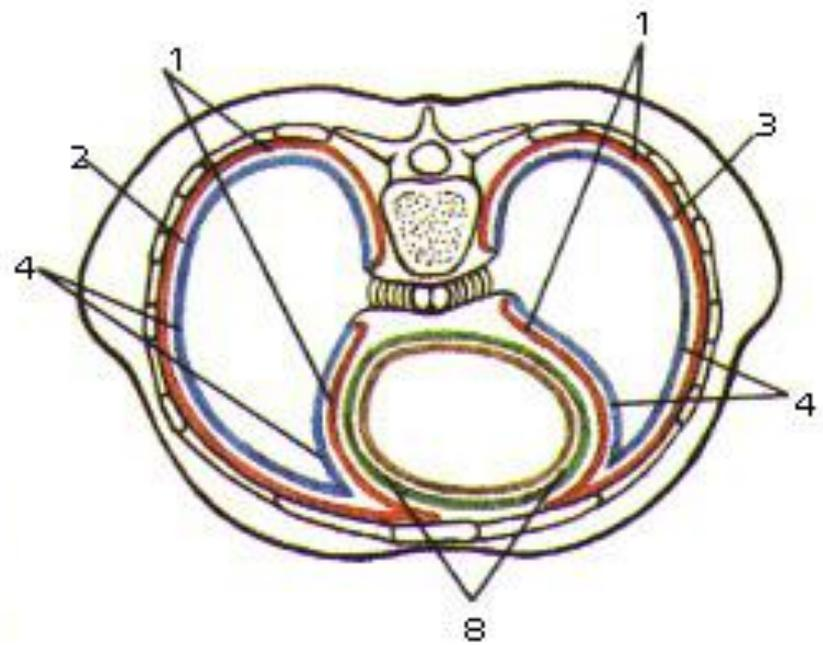

- 1 - pleura parietalis;
- 2 - cavitas pleuralis dextra;
- 3 - cavitas pleuralis sinistra;
- 4 - pleura visceralis (pulmonalis);
- 5 - lamina parietalis;

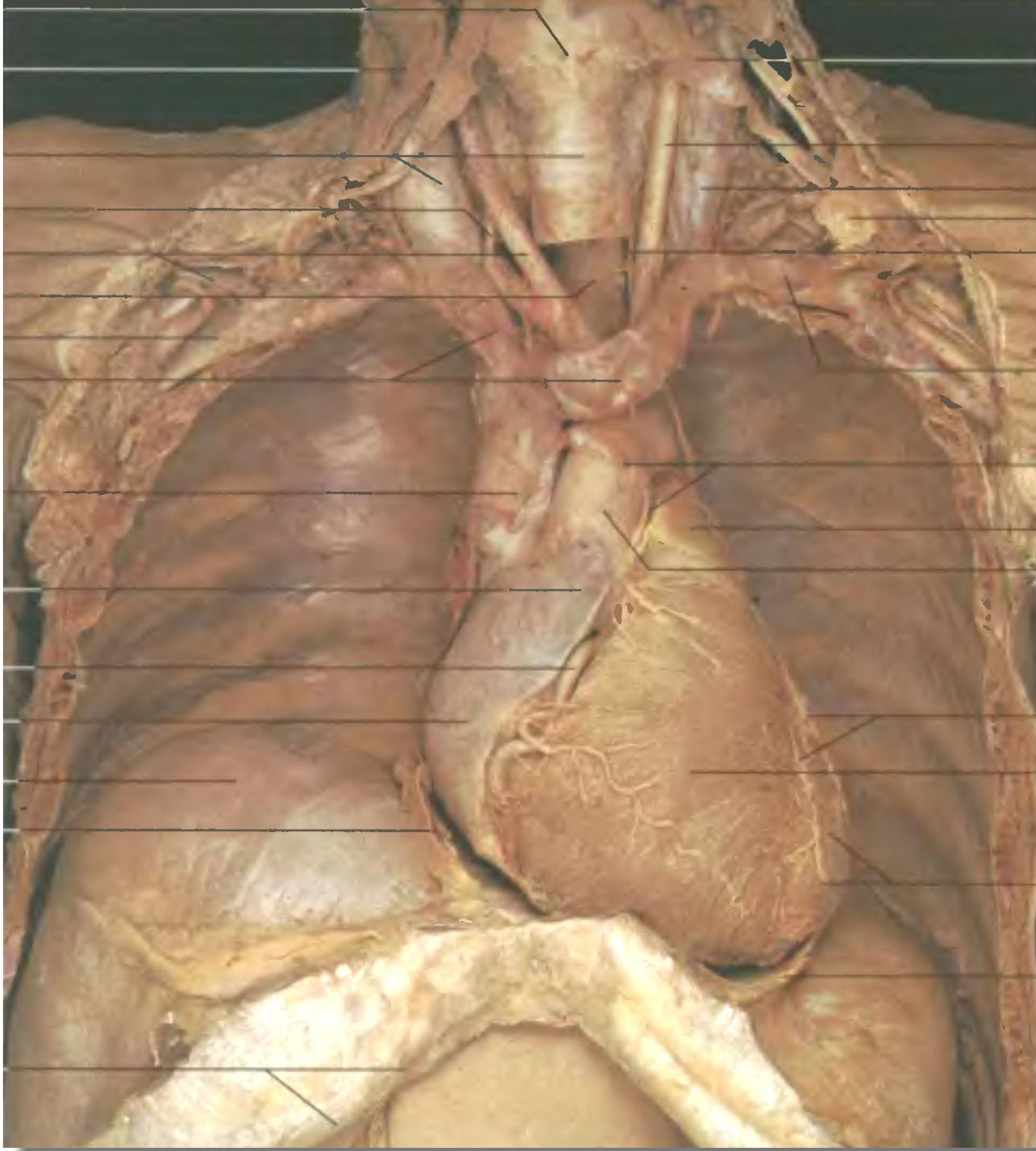

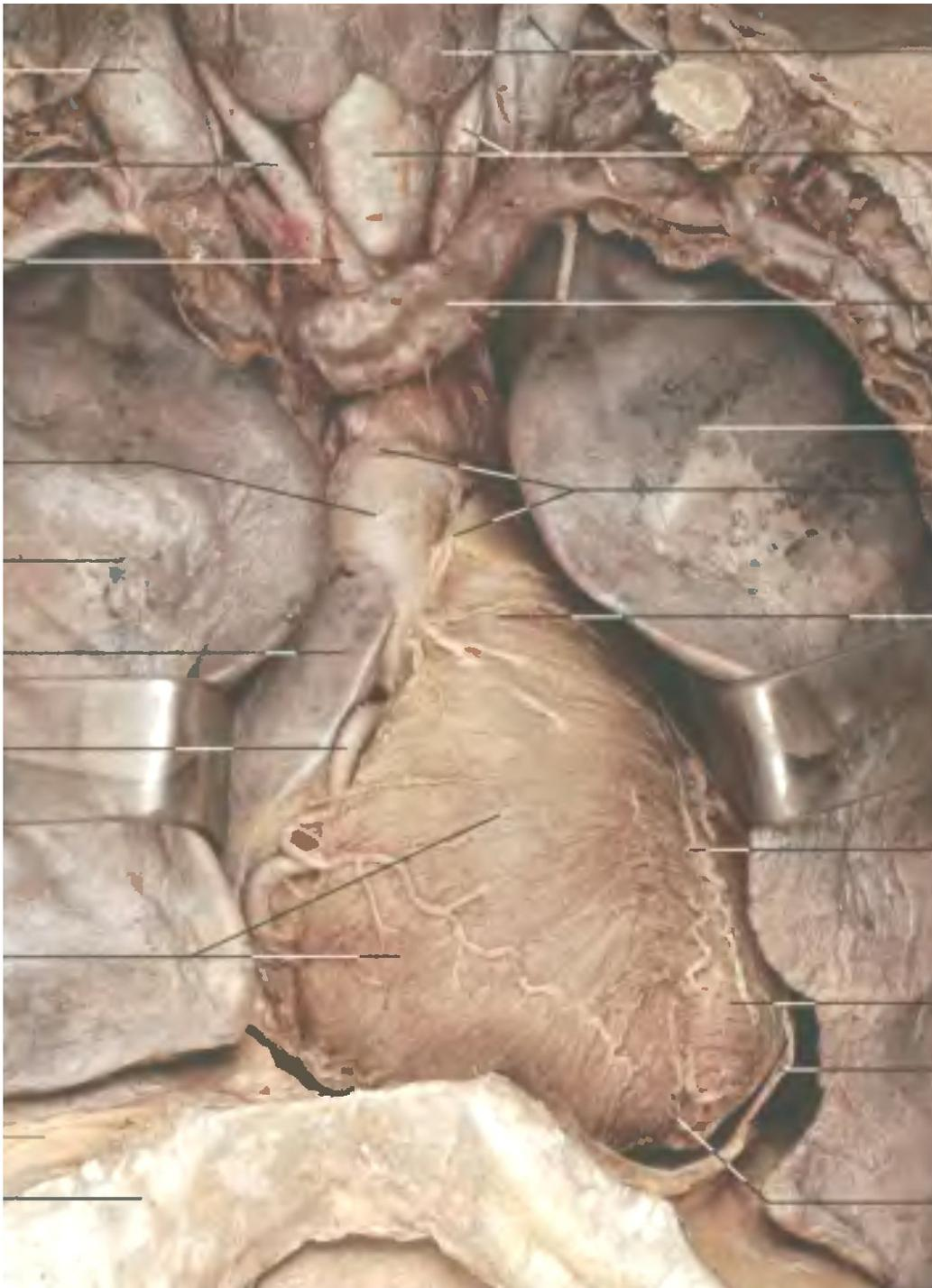

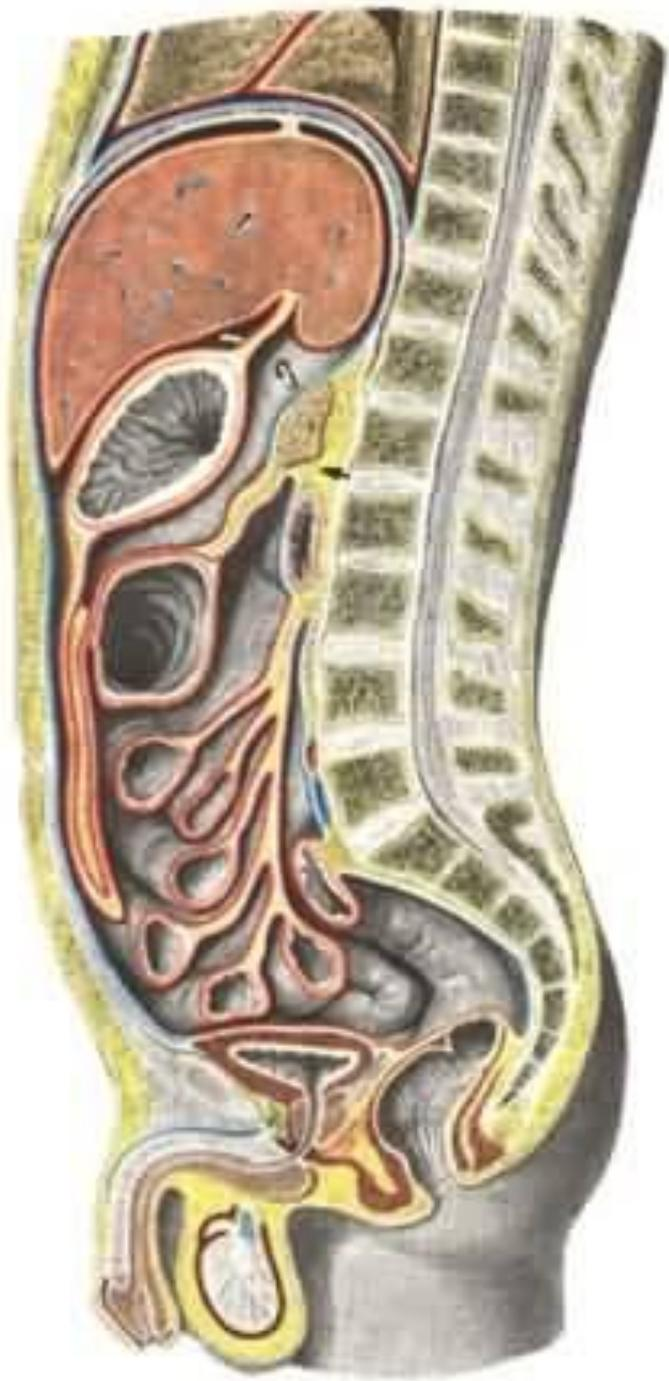

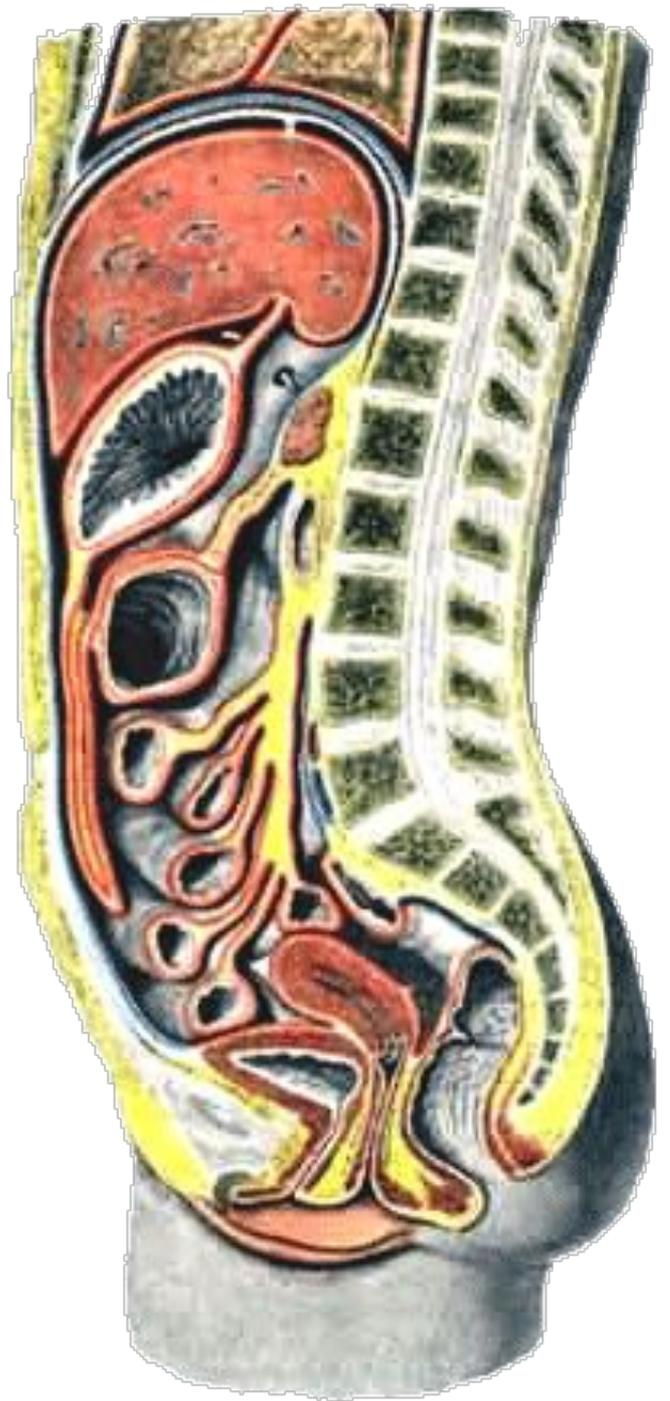

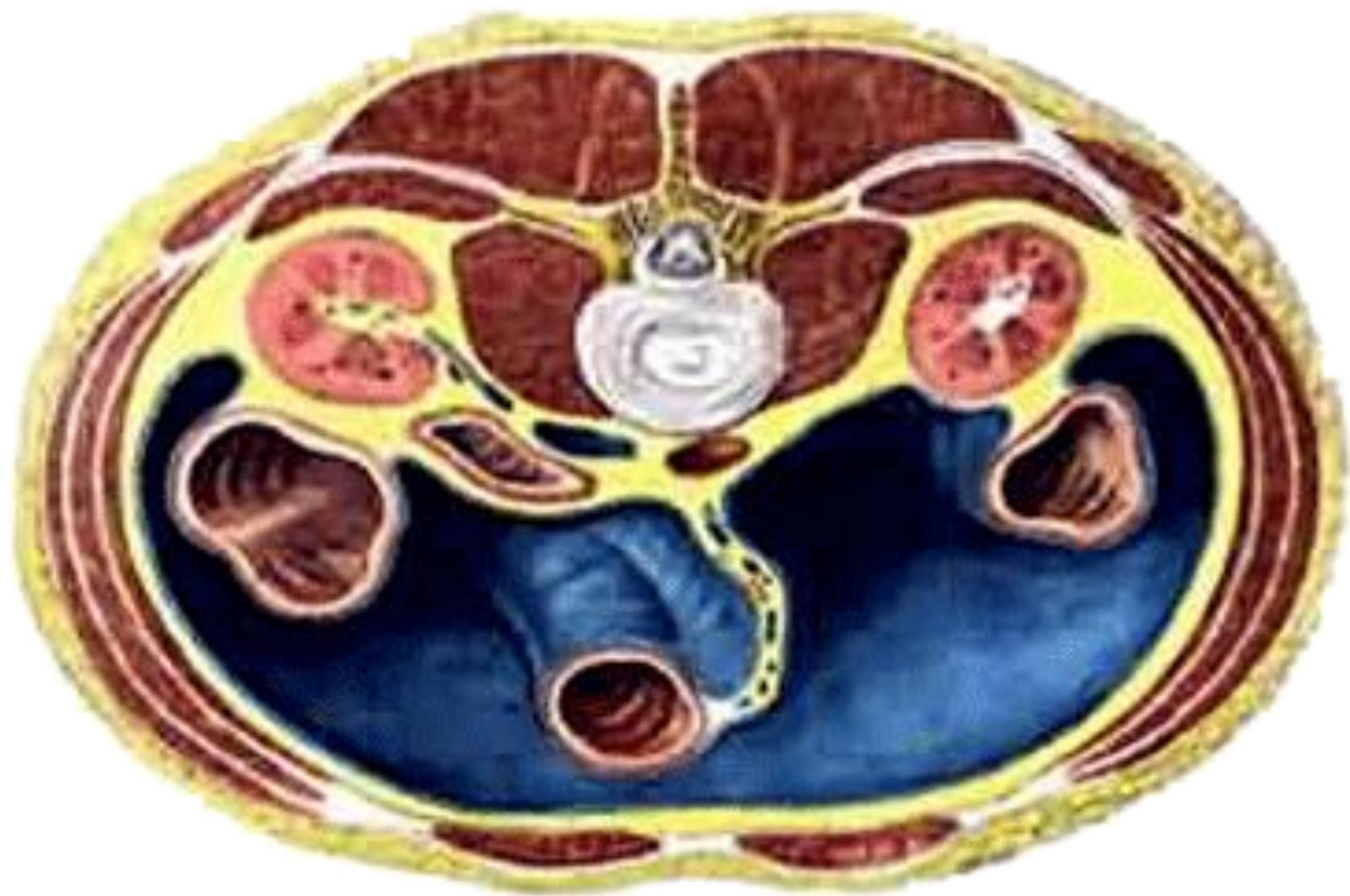

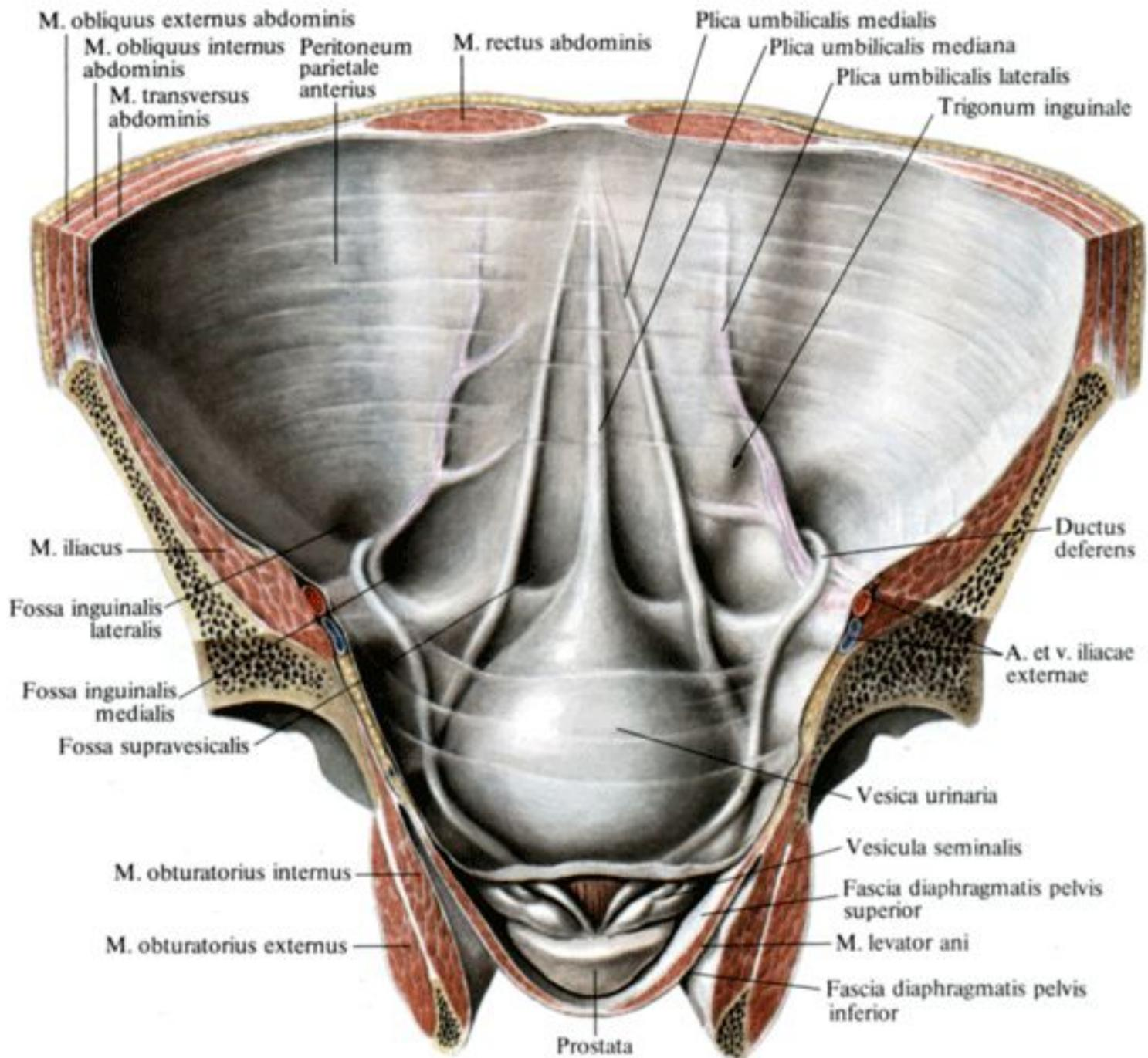

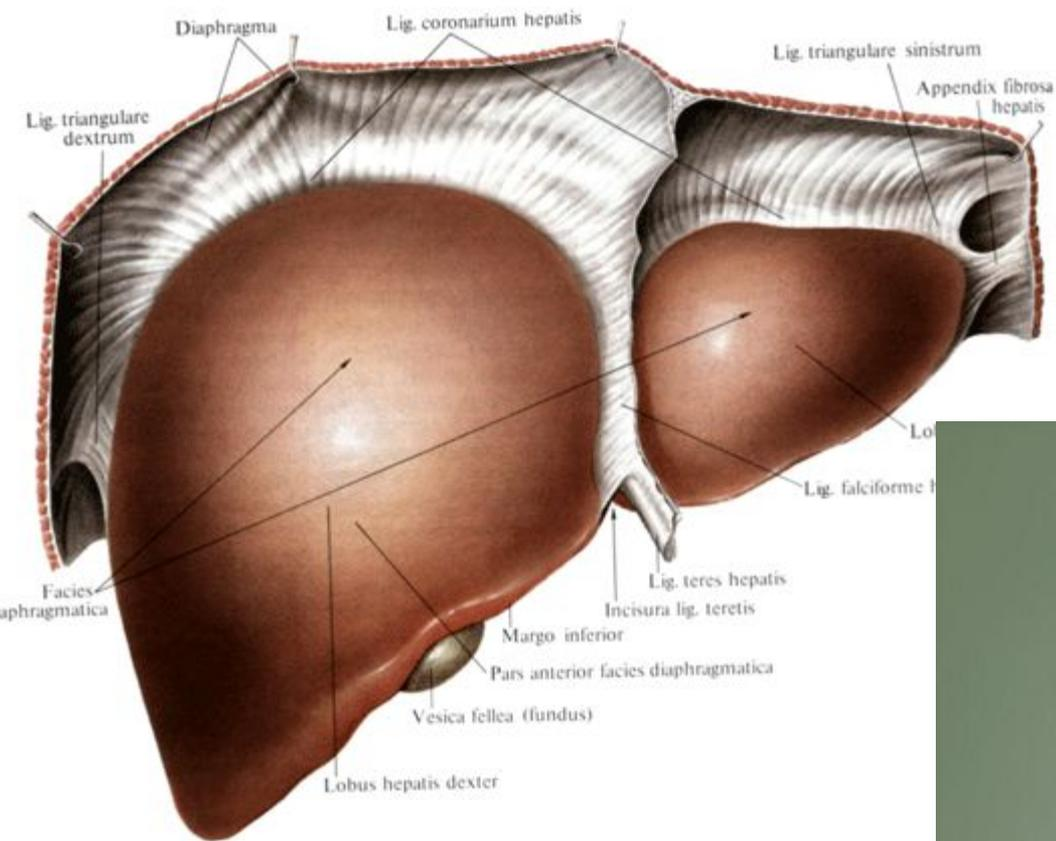

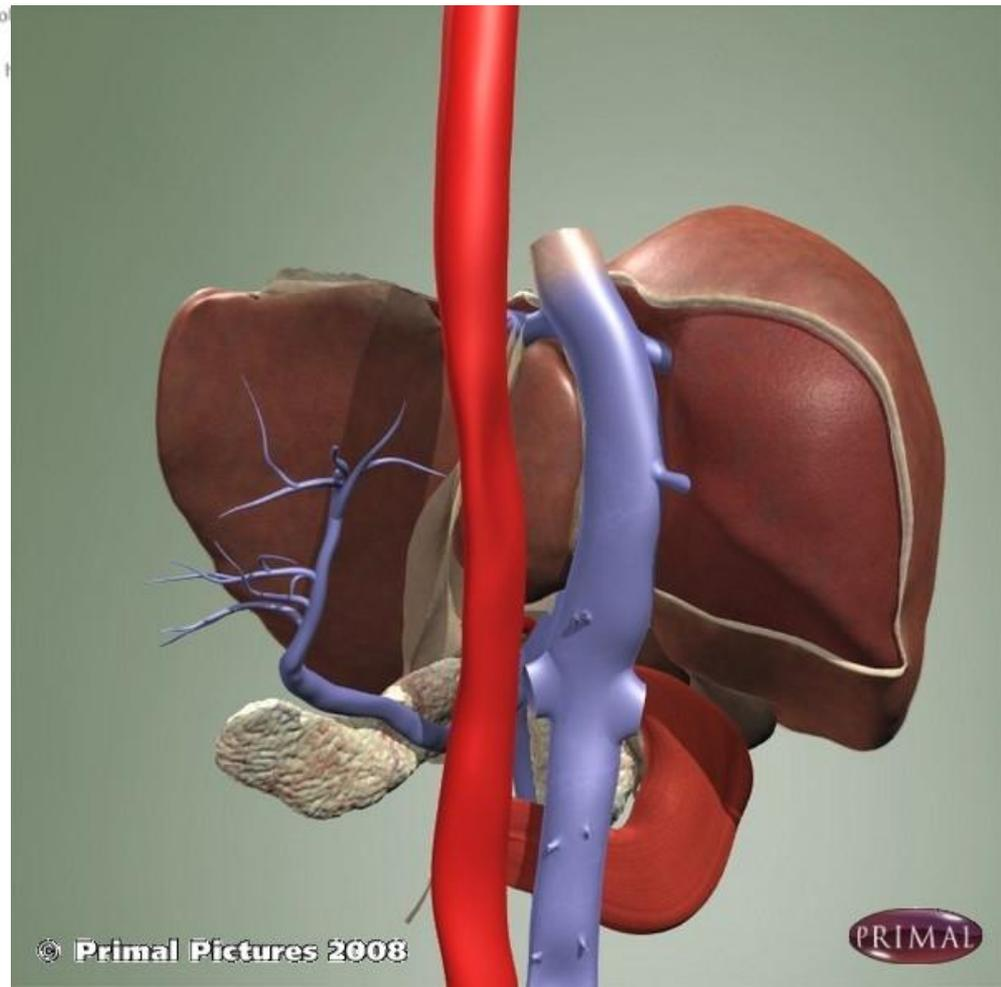

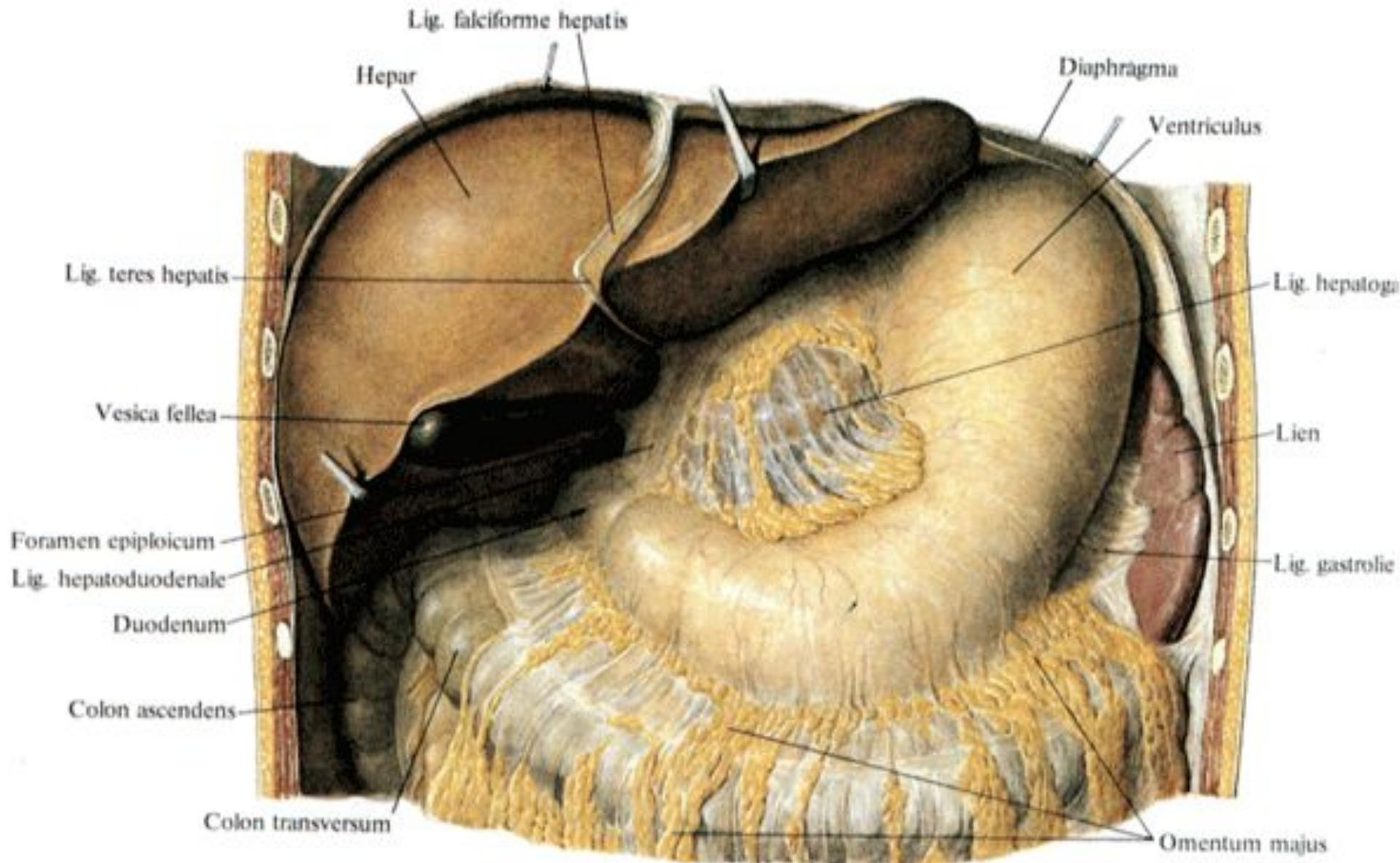

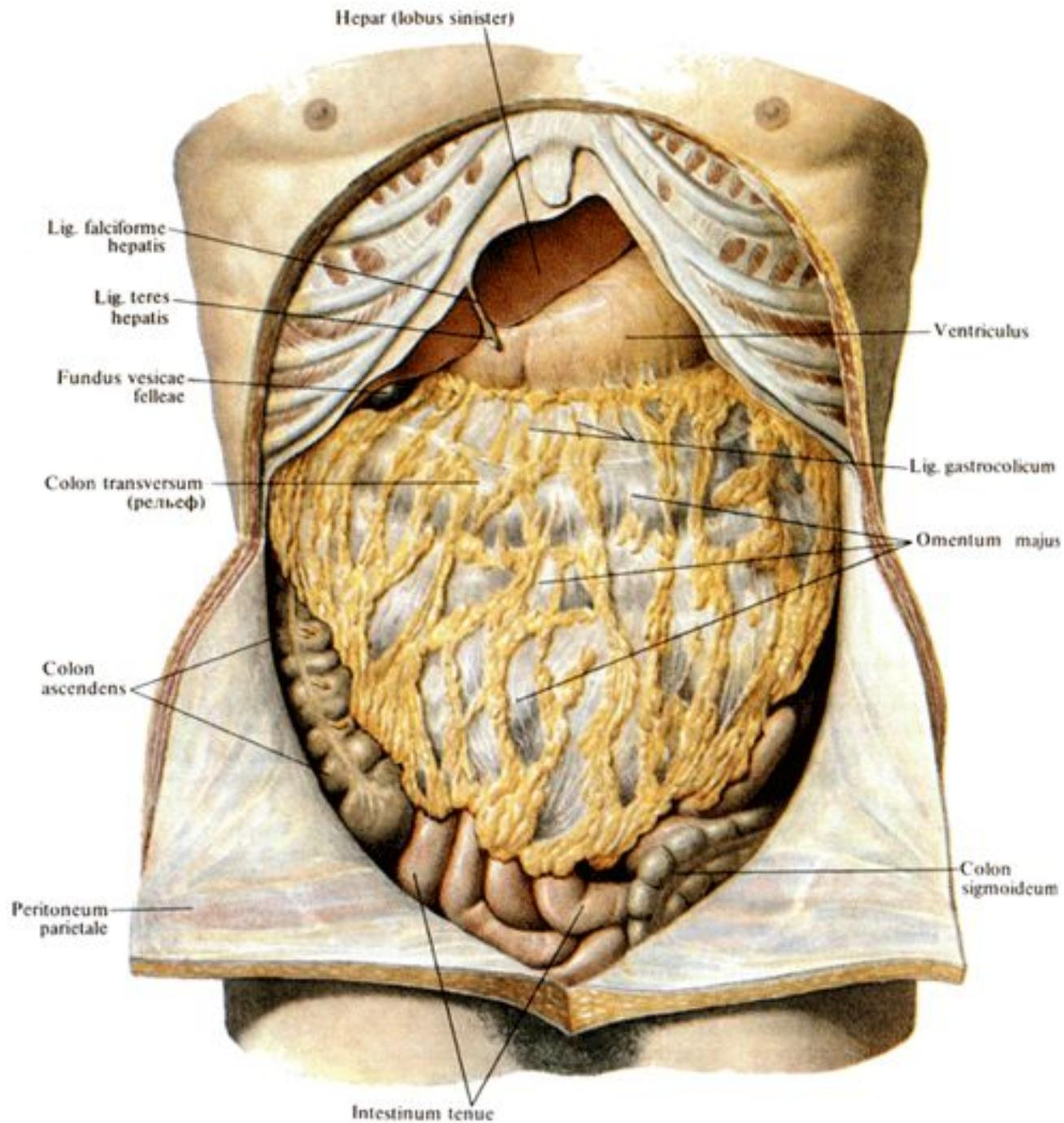

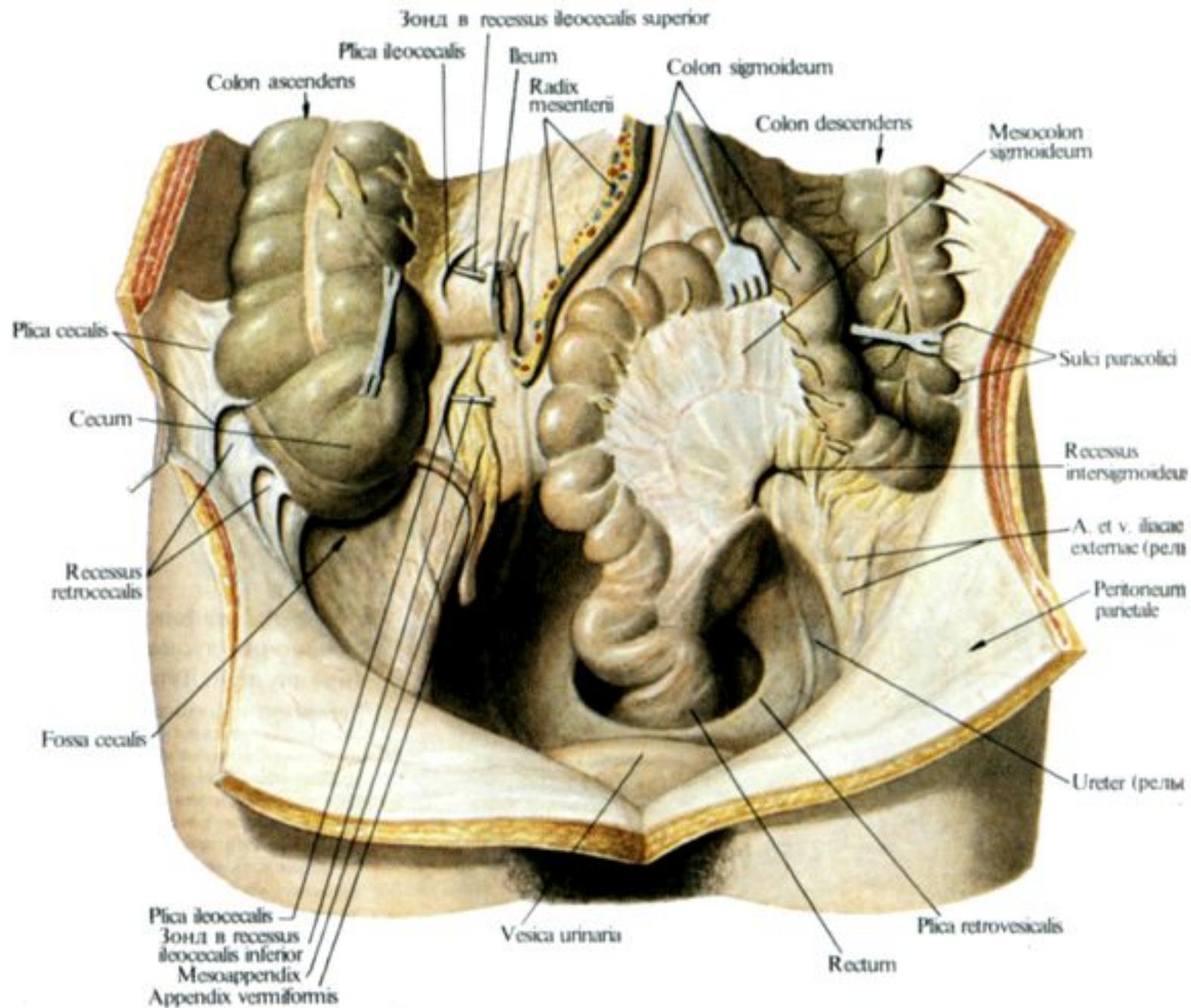

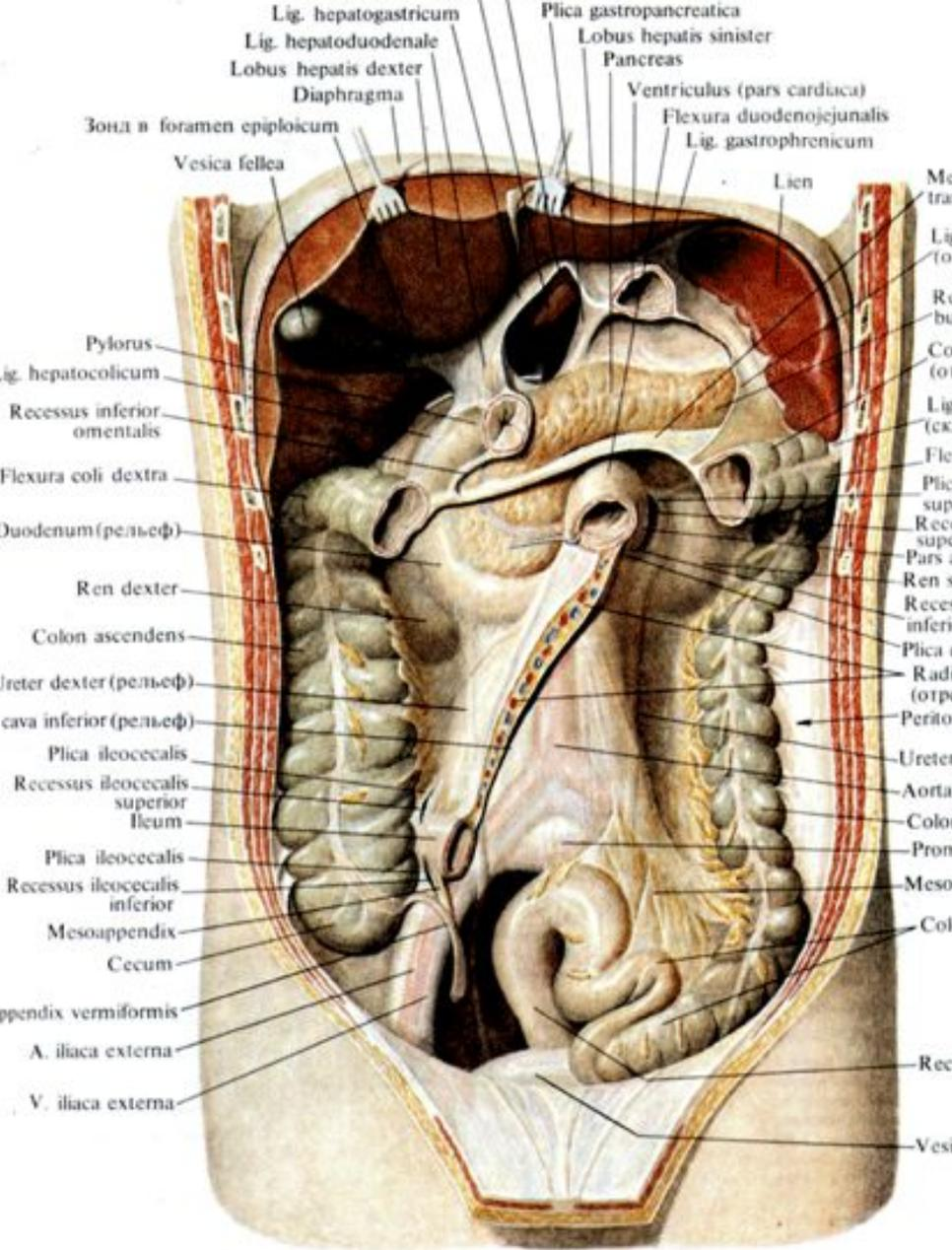

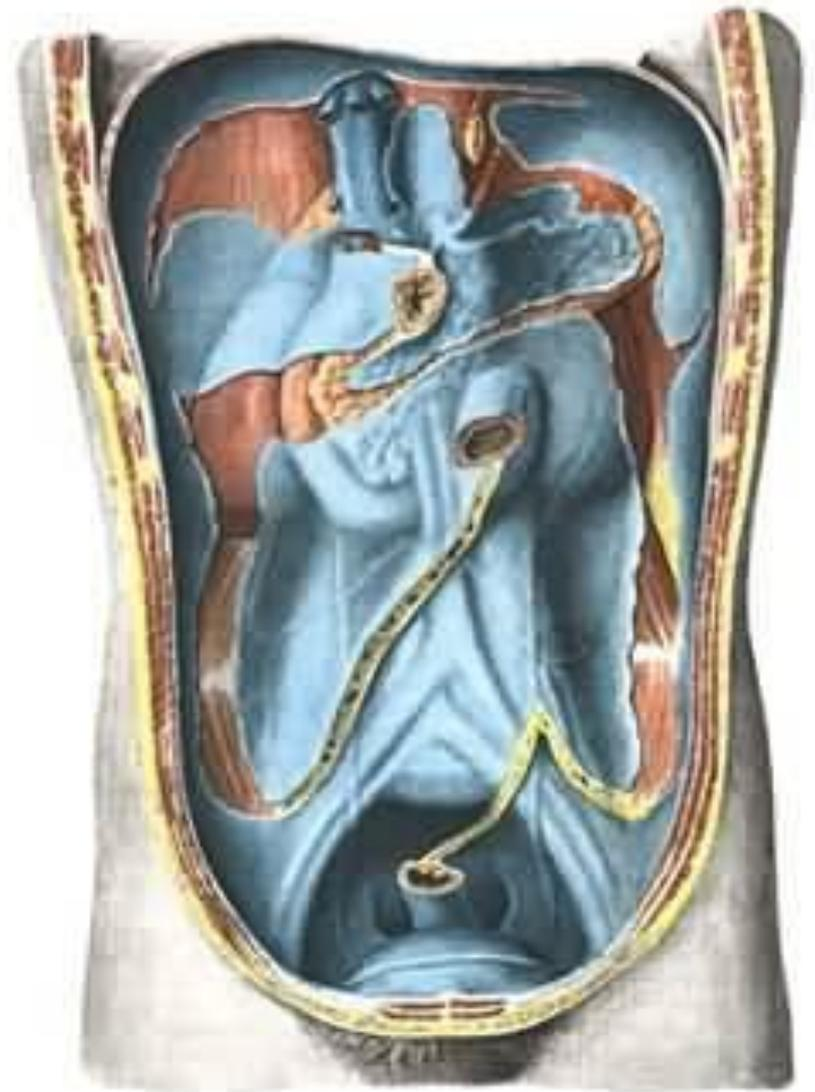

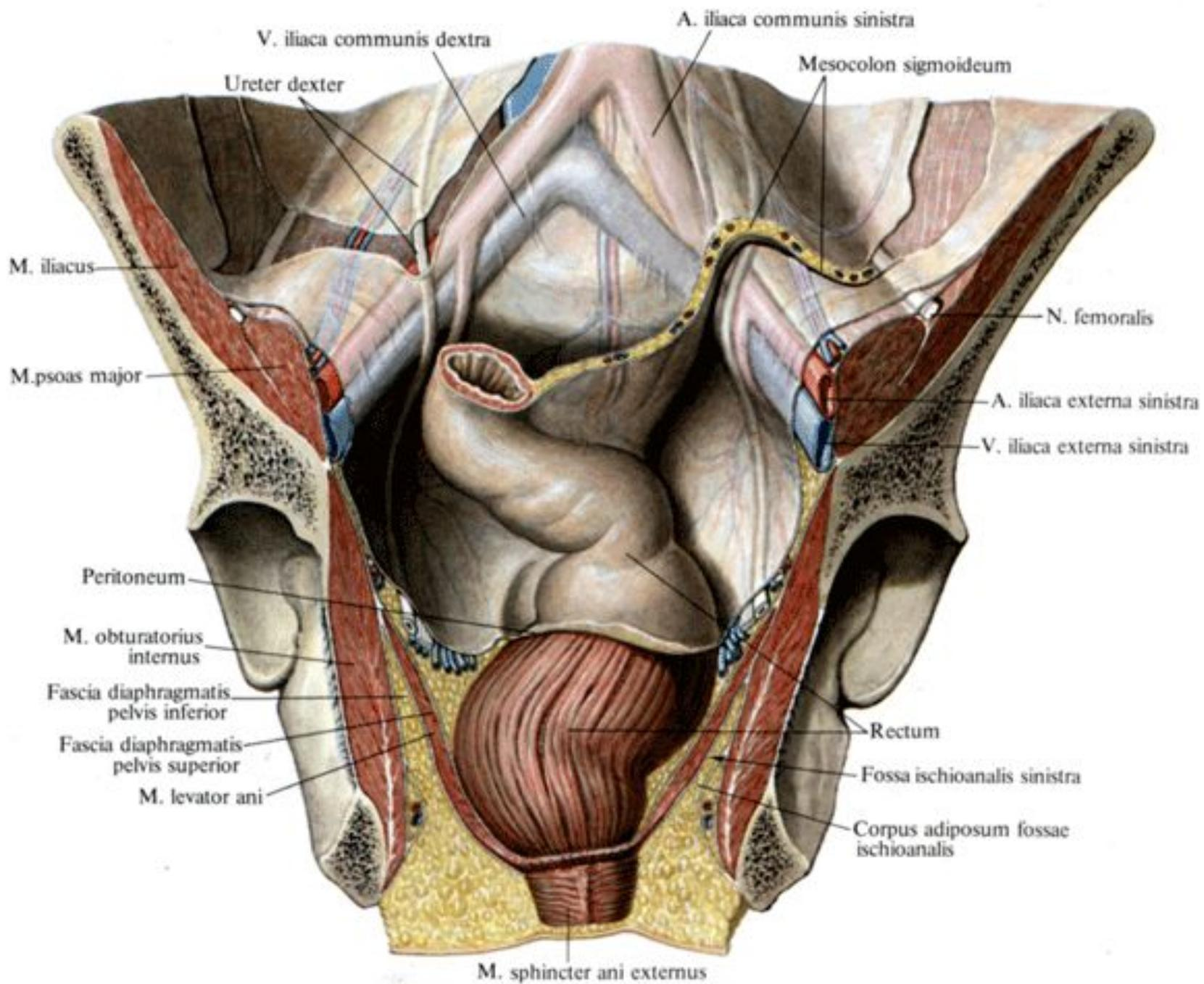

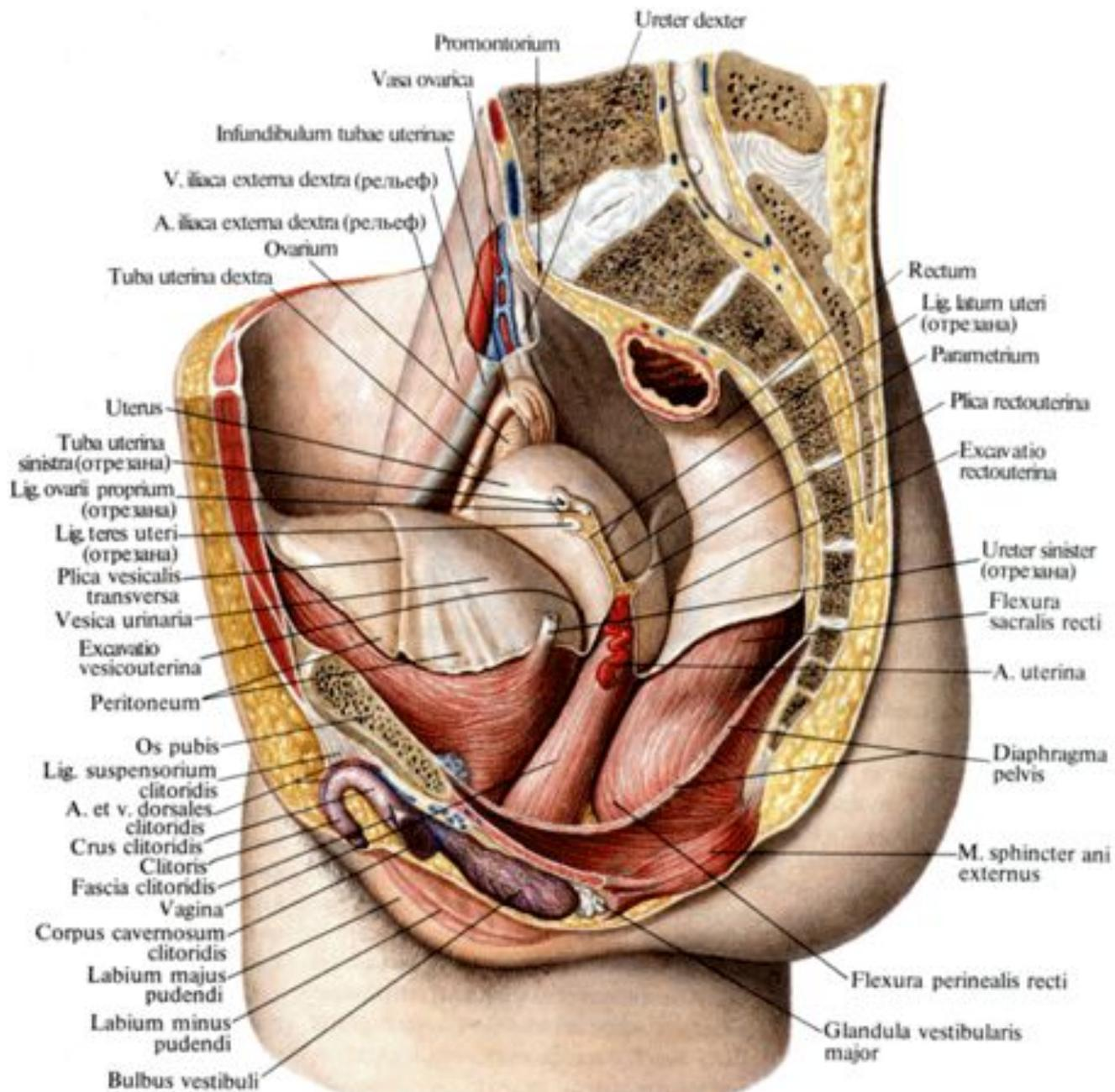

- Спасибо за внимание!