

СИБИРСКИЙ ГОСУДАРСТВЕННЫЙ
МЕДИЦИНСКИЙ УНИВЕРСИТЕТ

Os occipitale:

Вид снаружи

Вид изнутри



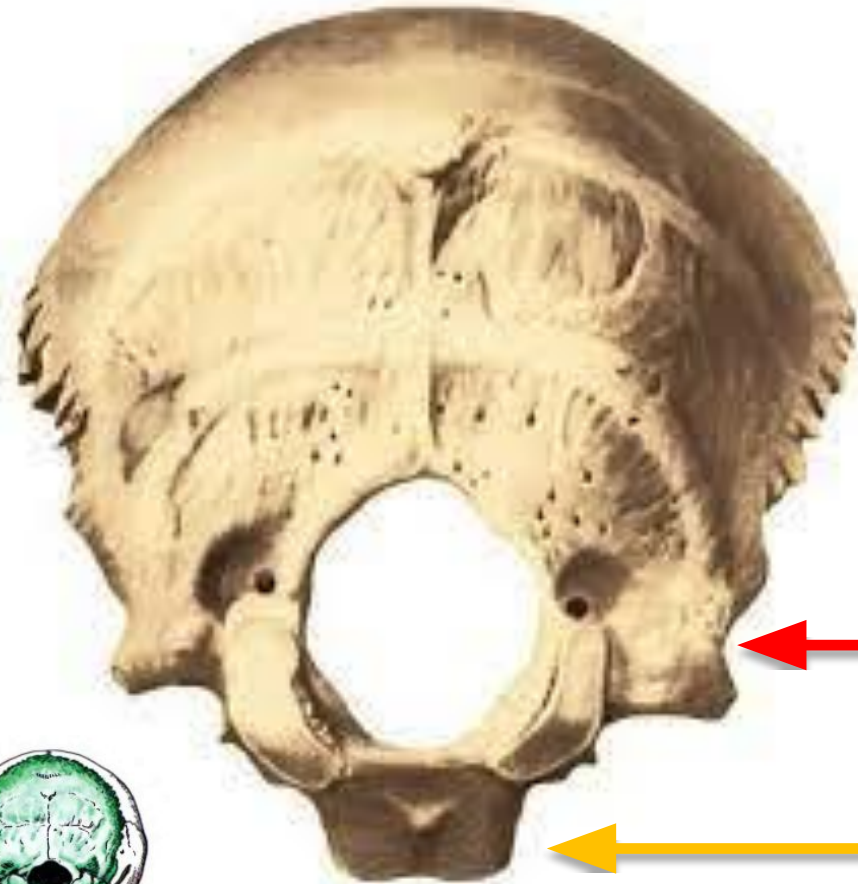

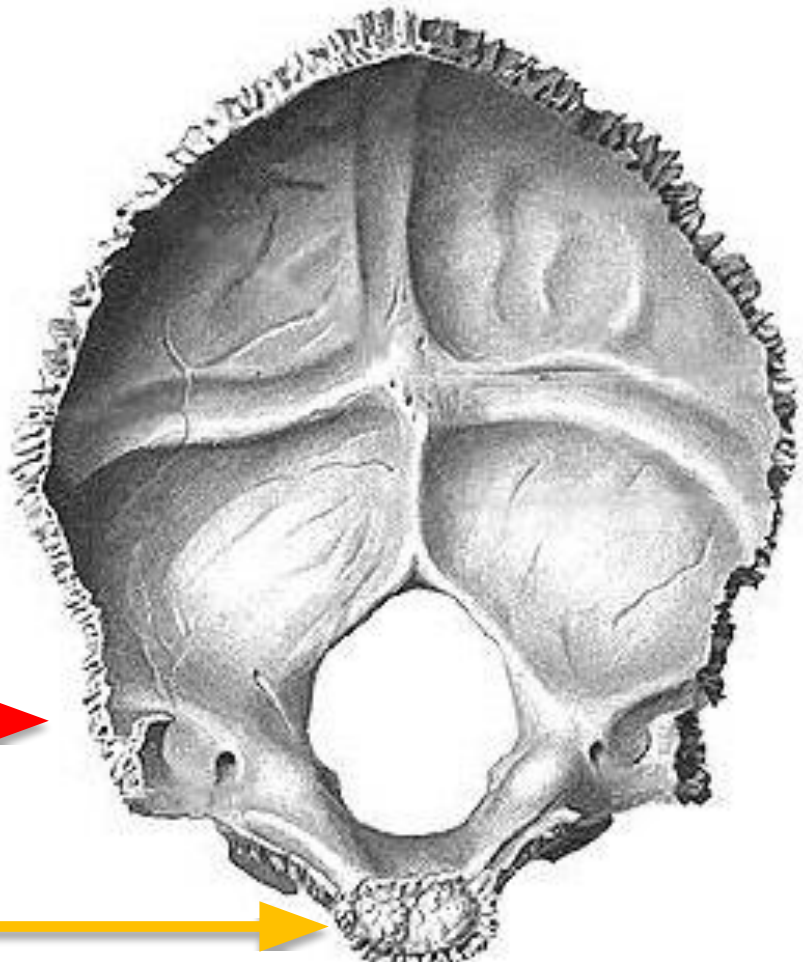

Squama occipitalis

Pars lateralis

Pars basillaris



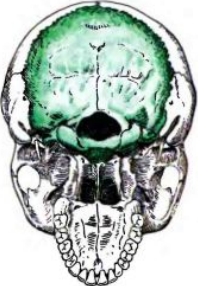

Os parietale:

Вид снаружи



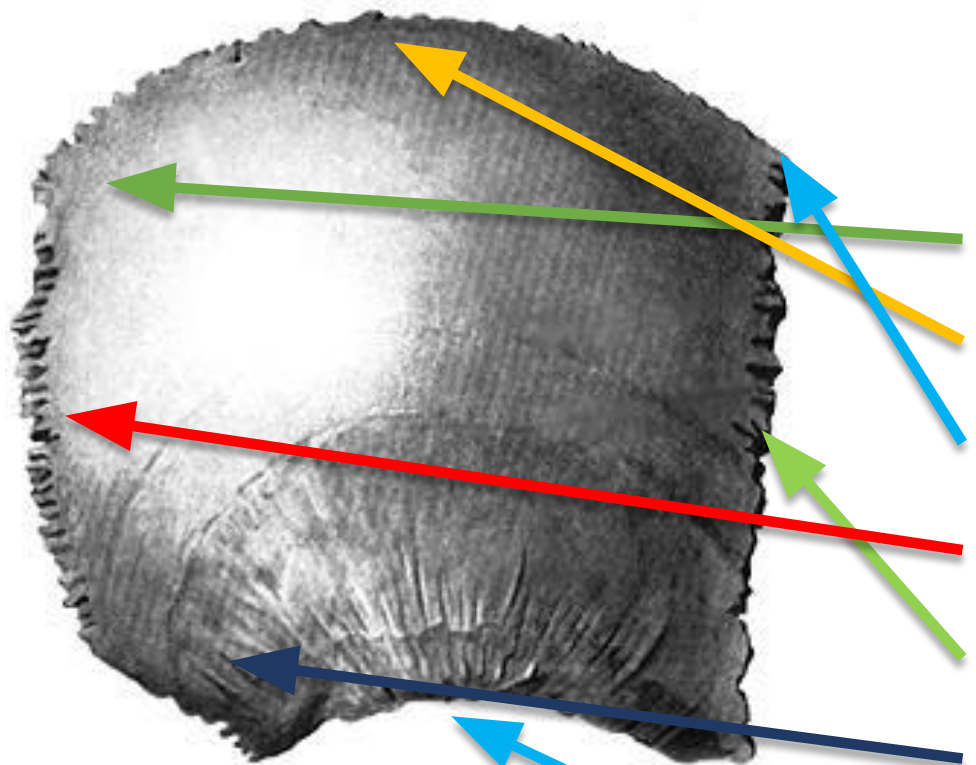

Angulus occipitalis

Margo sagittalis

Angulus frontalis

Margo occipitalis

Margo frontalis

Angulus mastoideus

Angulus sphenoidalis

Margo squamosus

Вид изнутри



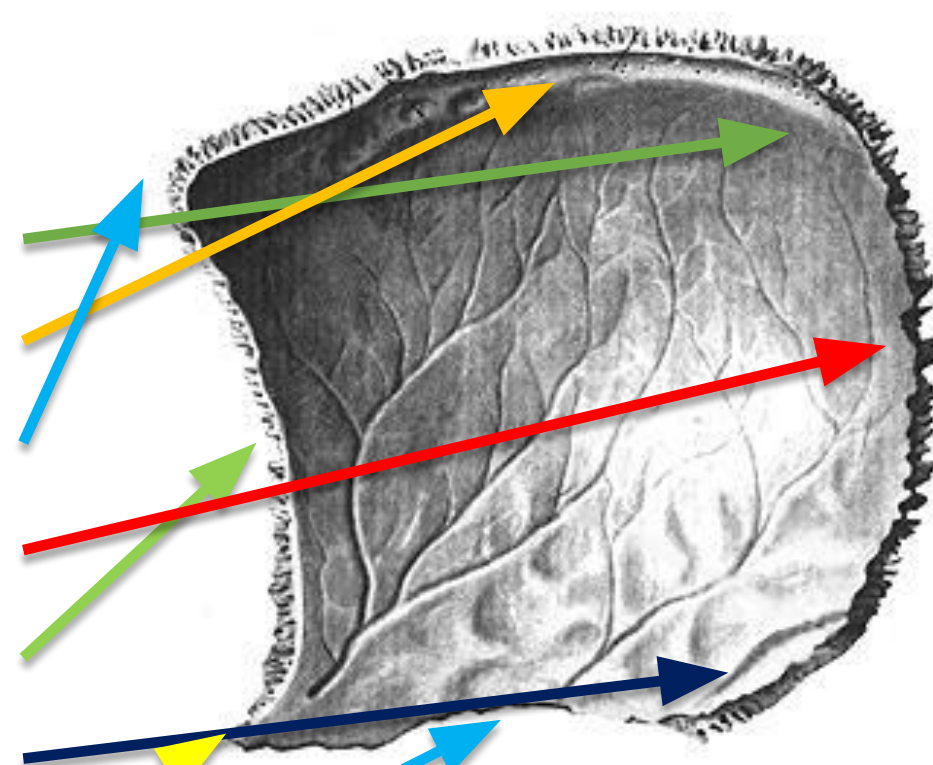

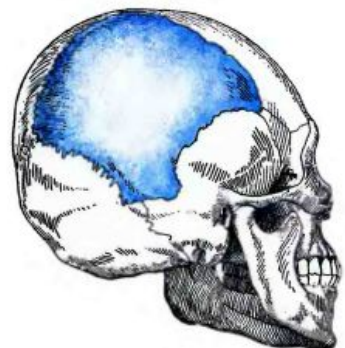

Os frontale:

Вид снаружи

Вид изнутри



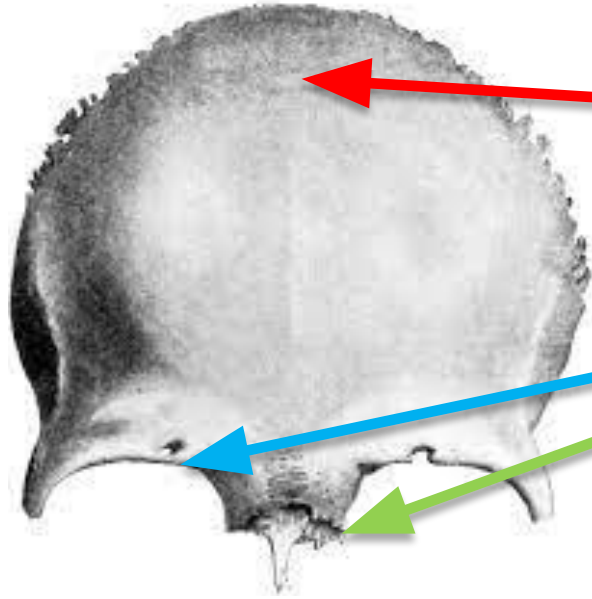

Squama frontalis

Pars orbitalis

Pars nasalis

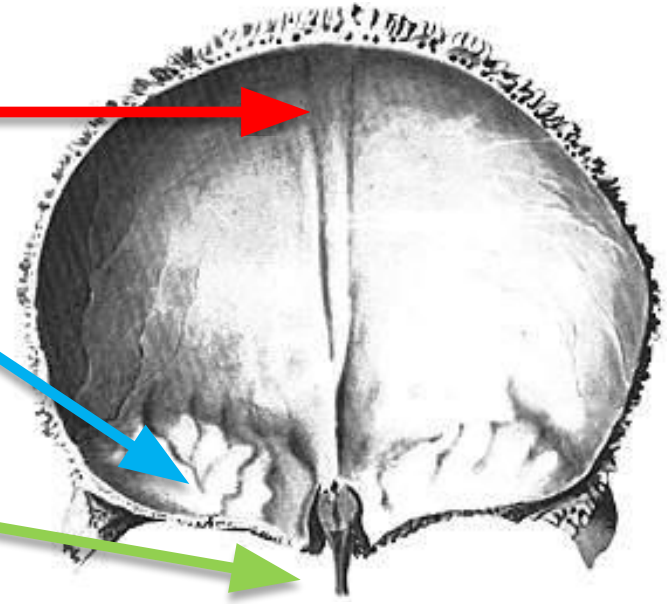

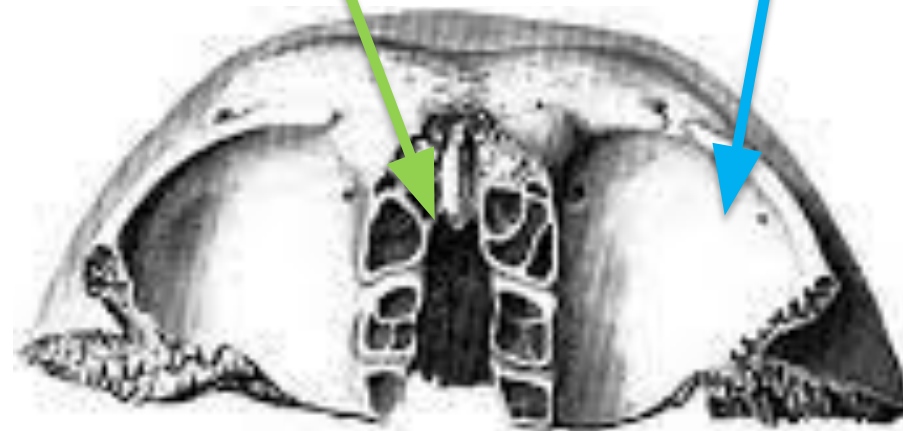

Вид снизу

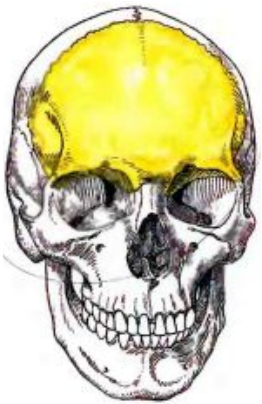

Os ethmoidale:

Вид снизу



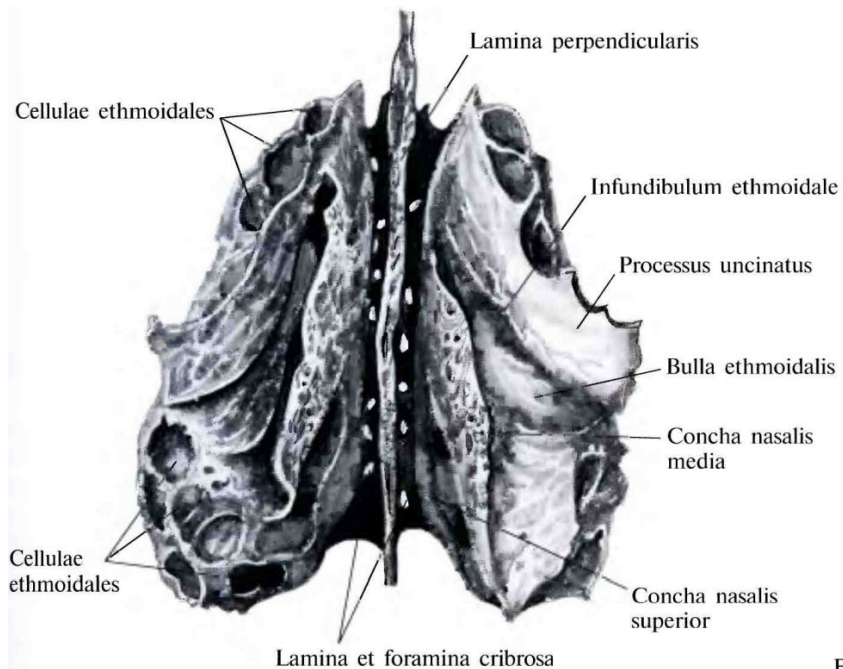

Вид сверху



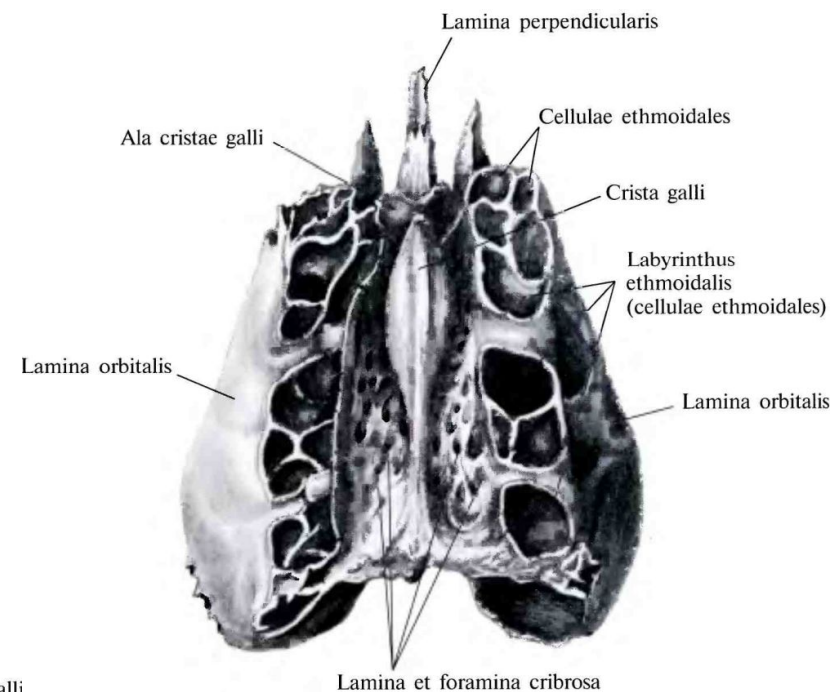

Вид справа



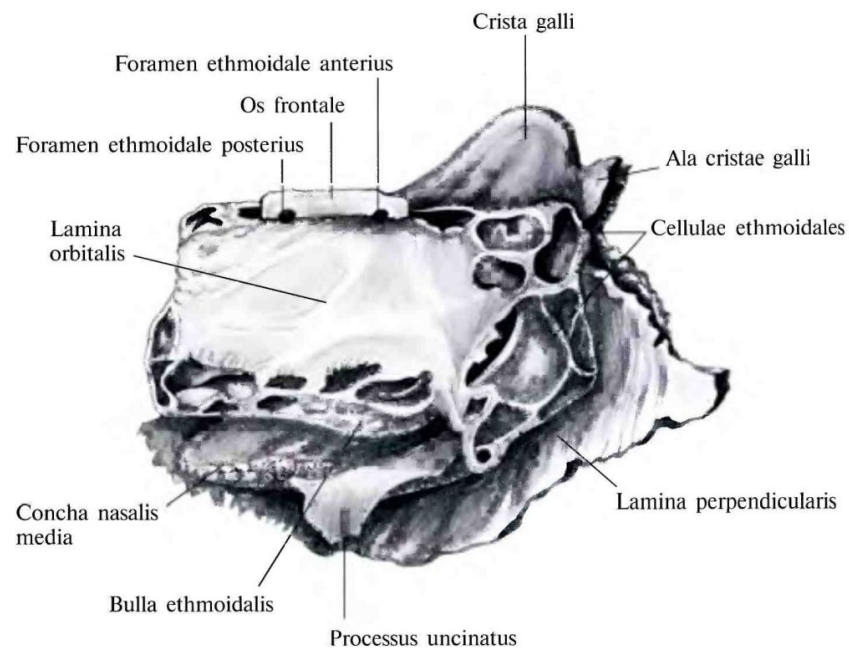

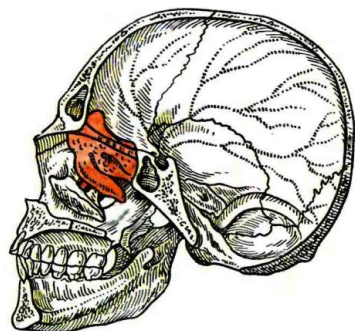

Os lacrimale et os nasale:



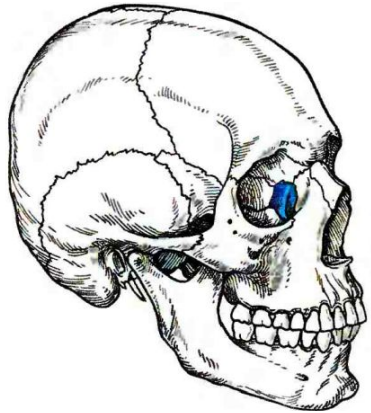

Os lacrimale
(правая)



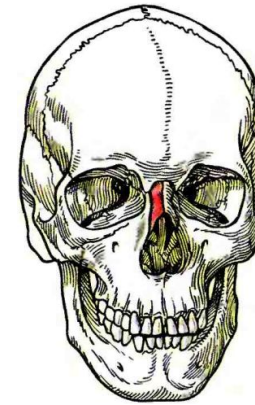

Os nasale
(правая)

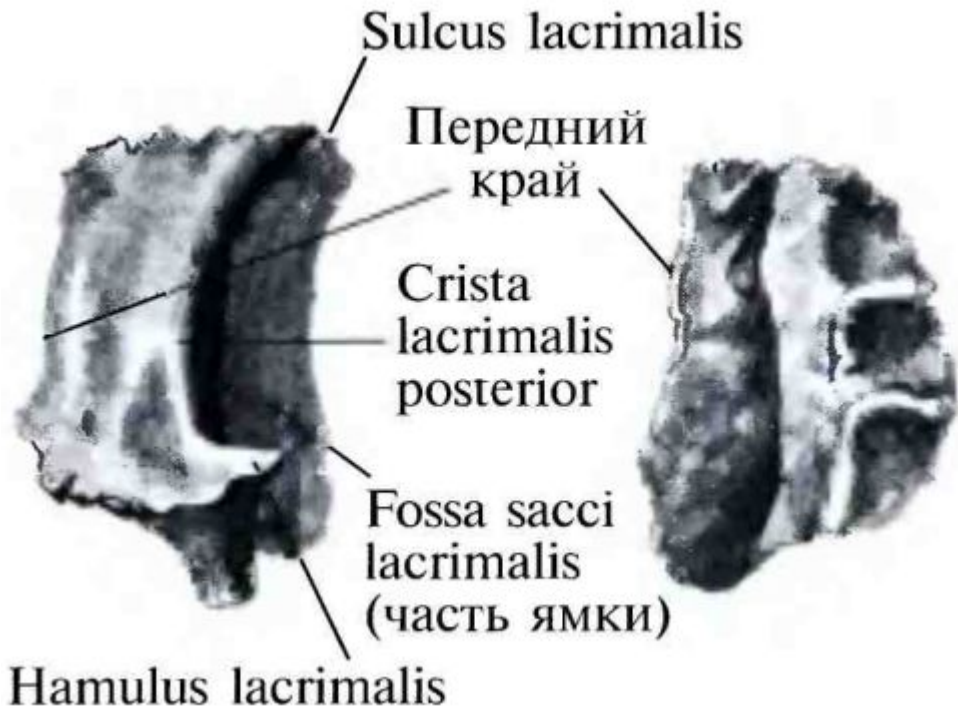

Sulcus ethmoidalis

Concha nasalis inferior (правая):

Вид изнутри



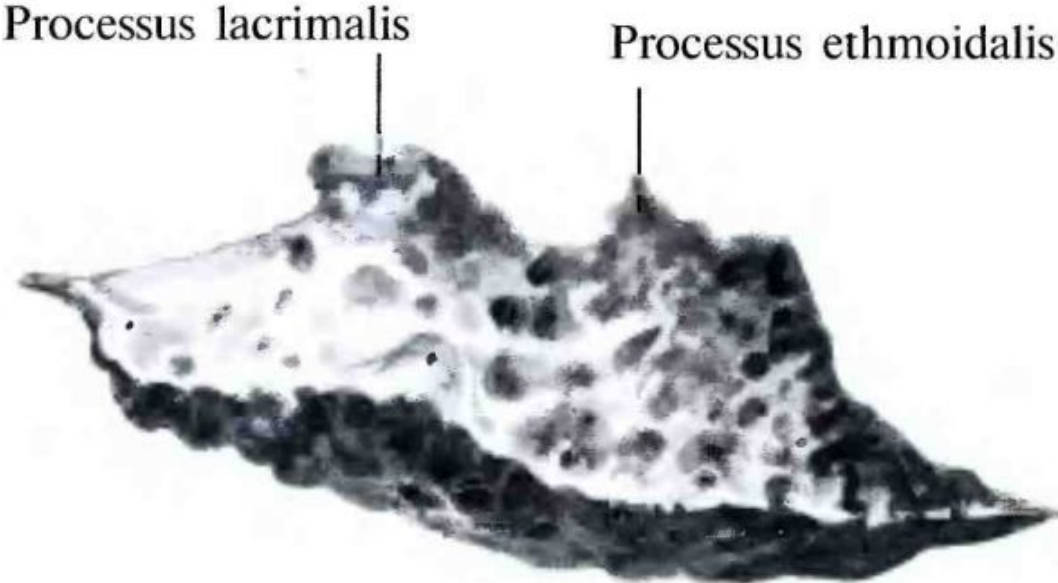

Вид снаружи



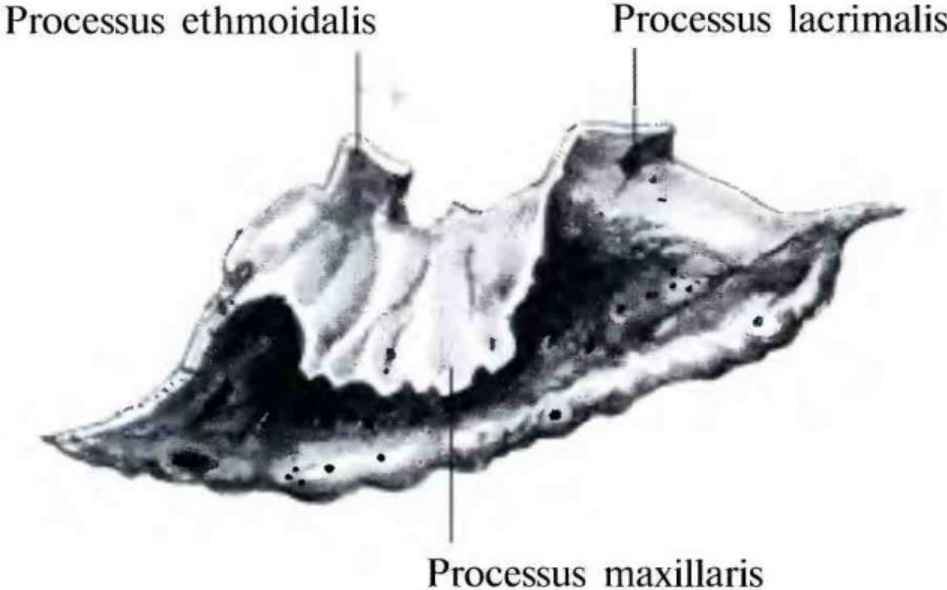

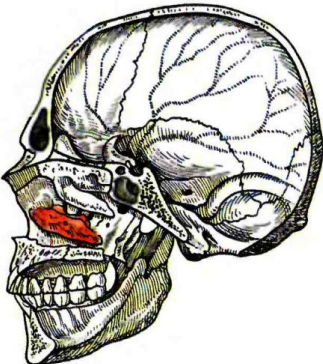

Vomer:

Вид справа

Вид сверху

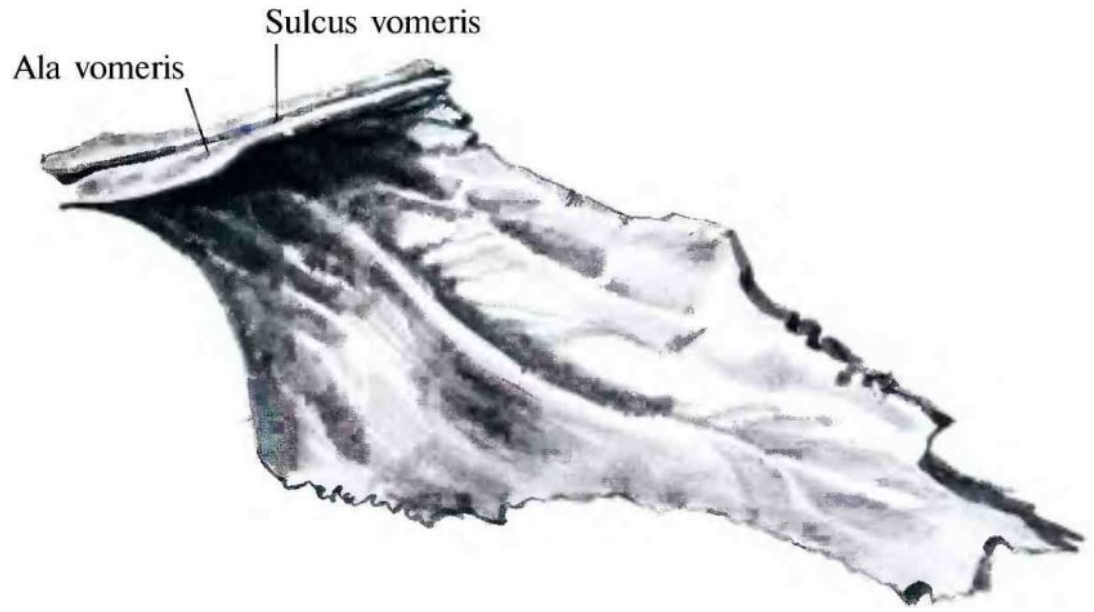

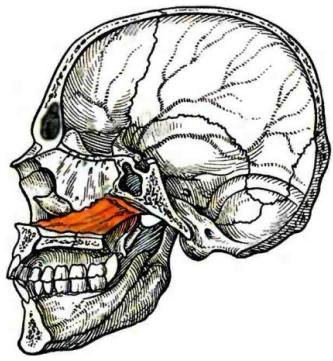

Os zygomaticum (правая):

Вид снаружи



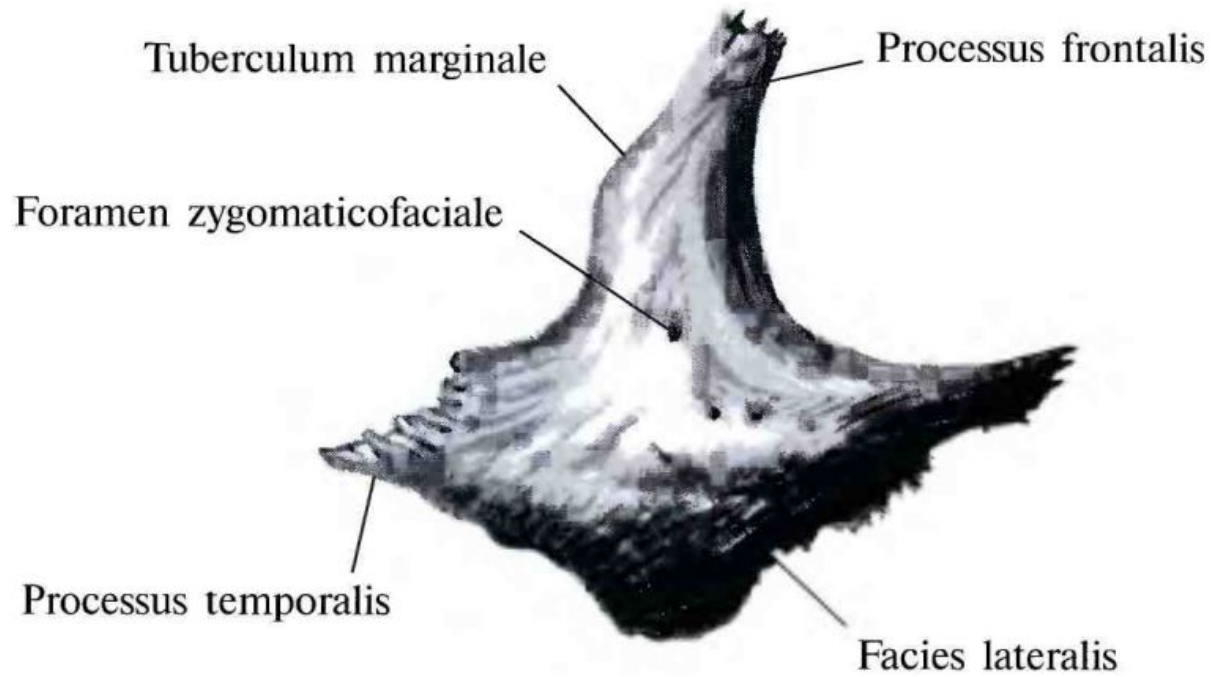

Вид изнутри





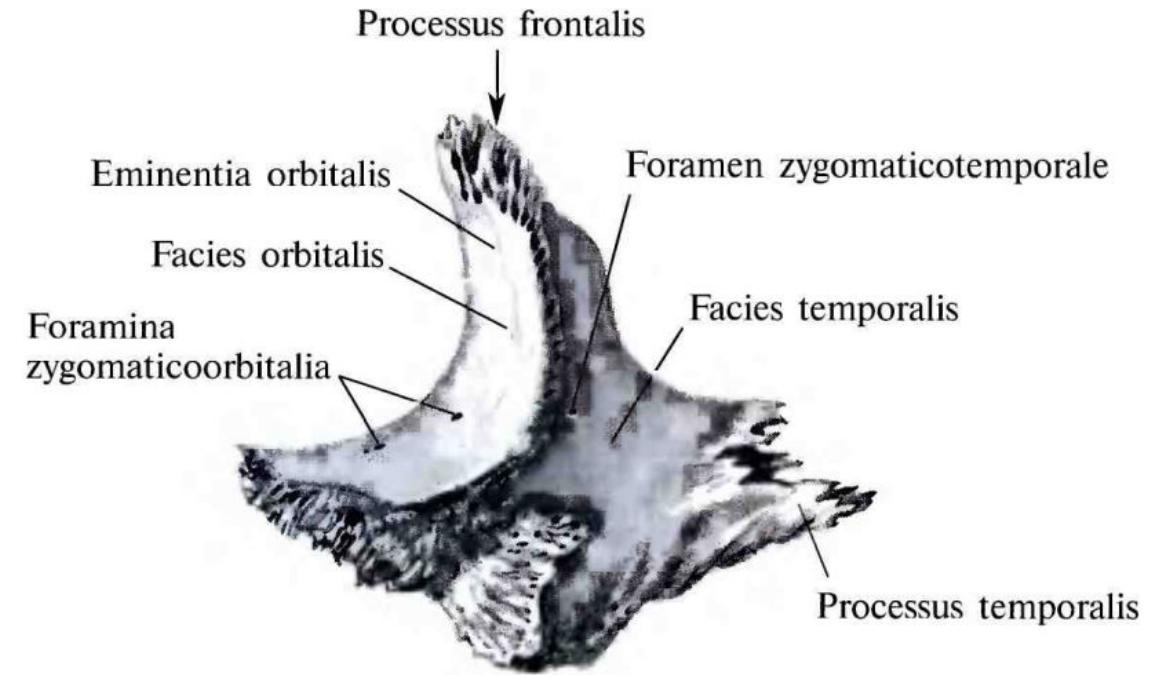

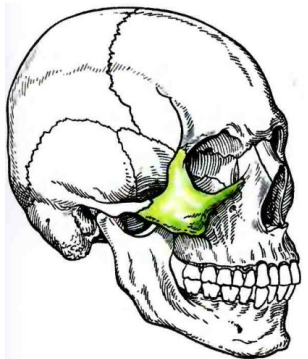

СИБИРСКИЙ ГОСУДАРСТВЕННЫЙ
МЕДИЦИНСКИЙ УНИВЕРСИТЕТ