

Будова печінки та селезінки

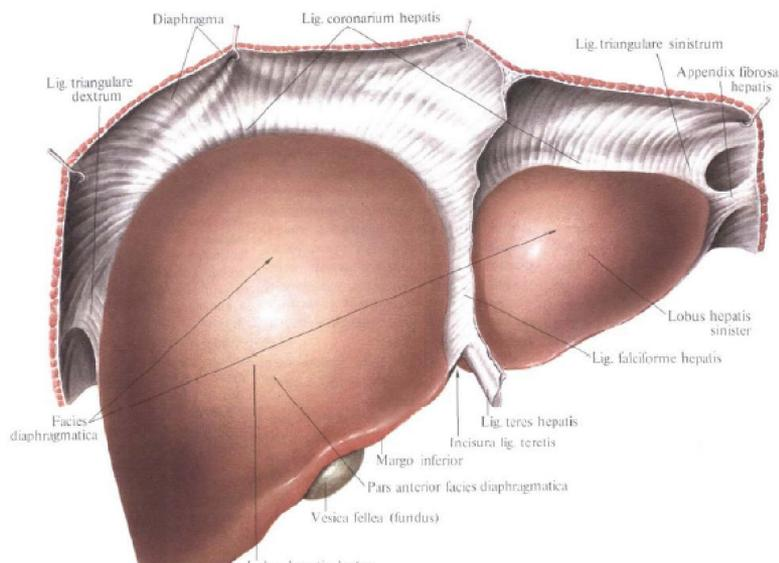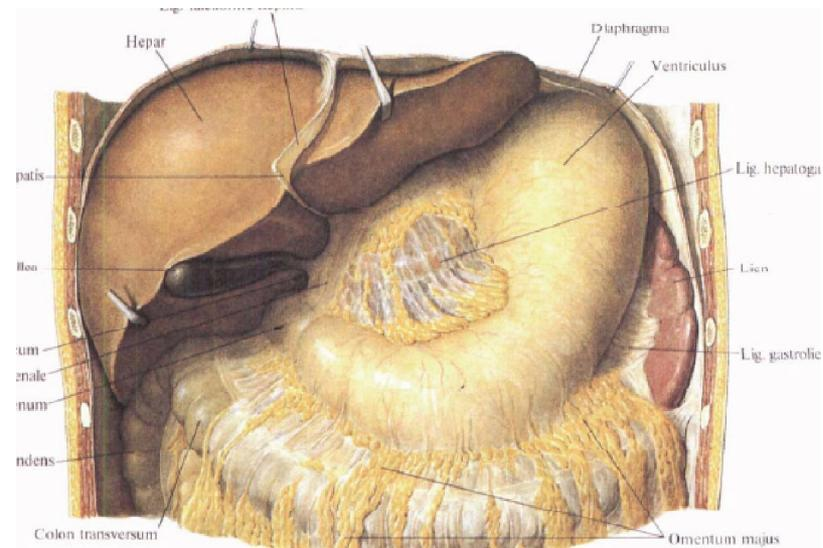

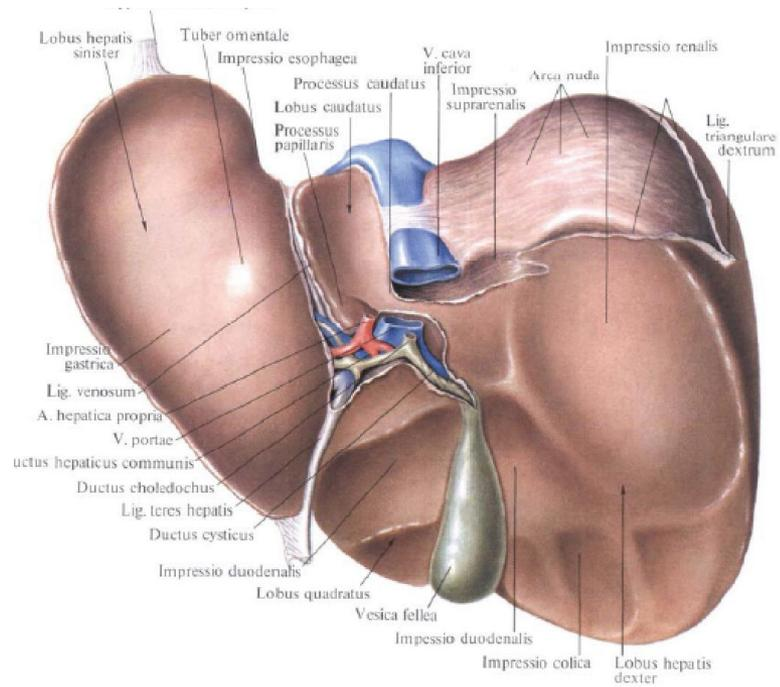

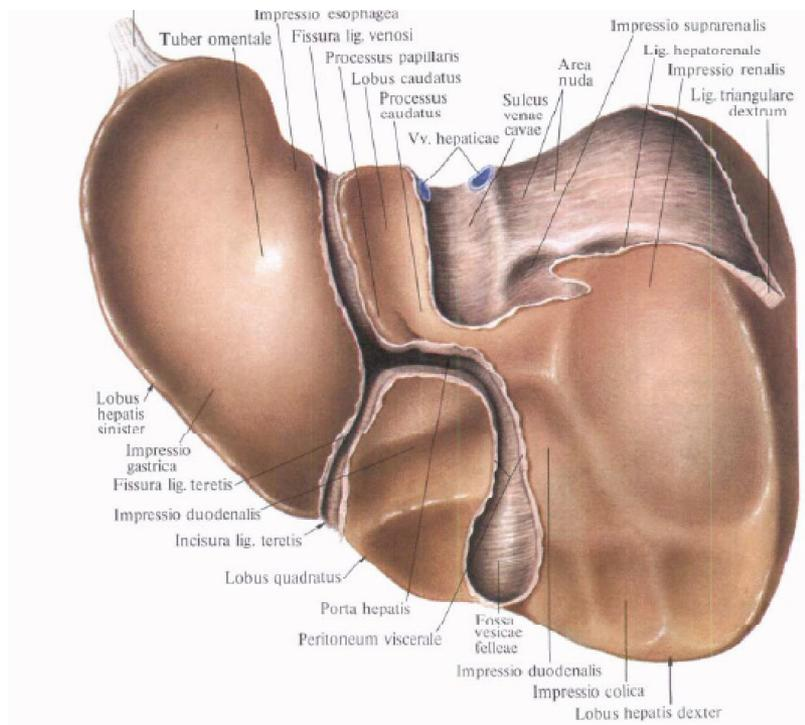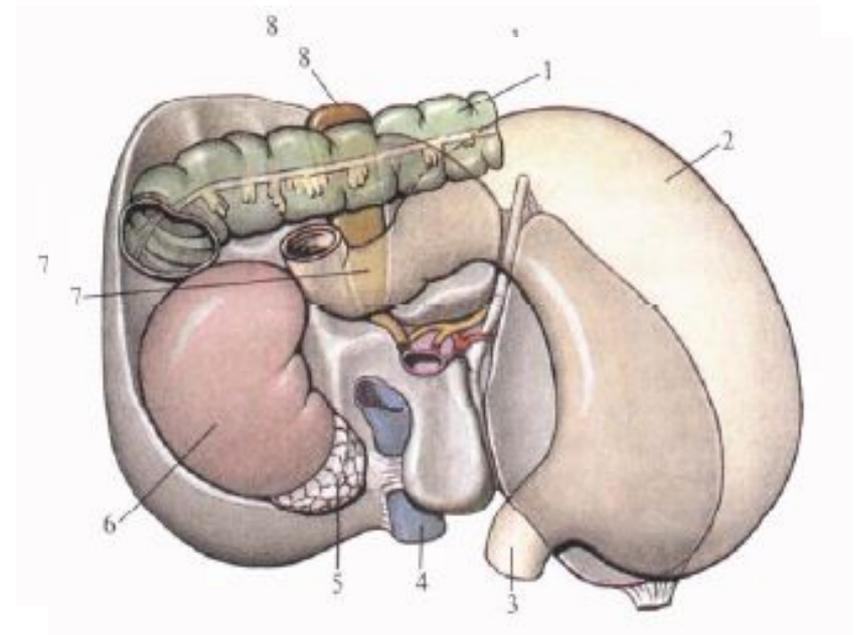

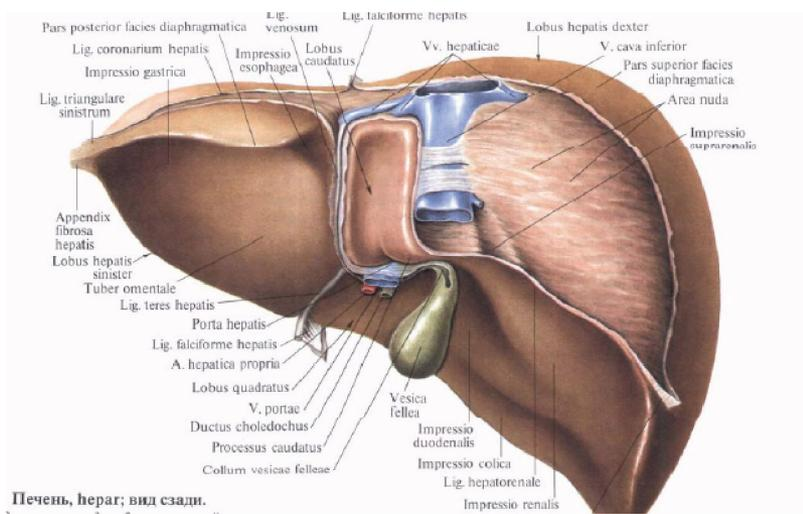

Печень, гепат; вид сзади.

Печінкова долька

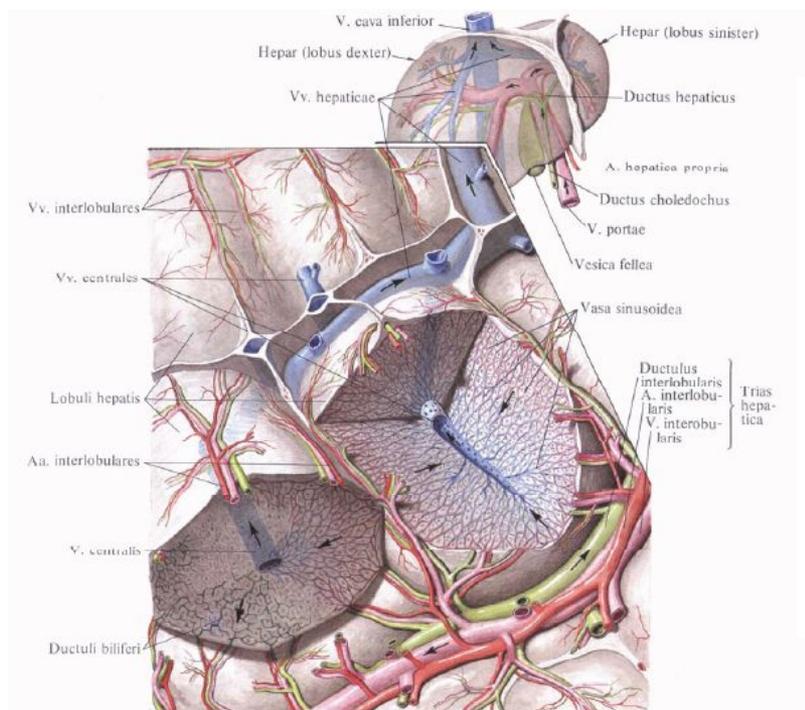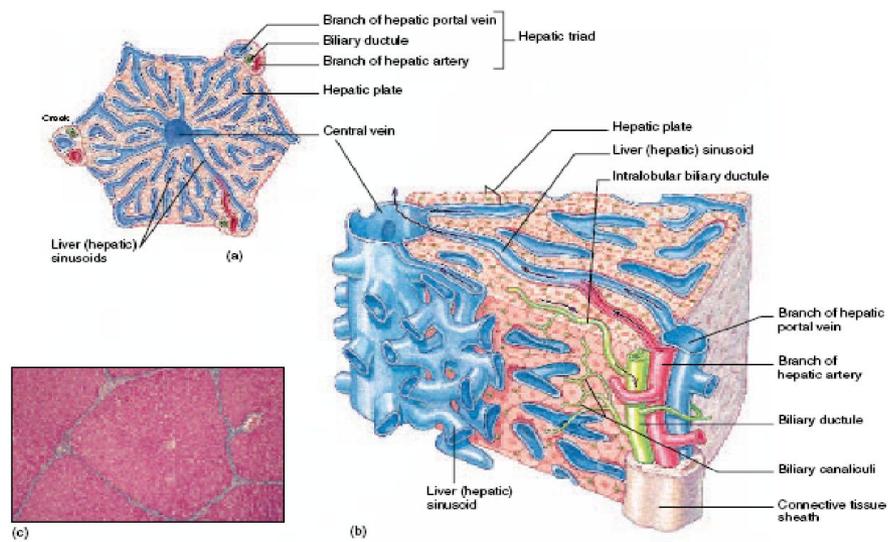

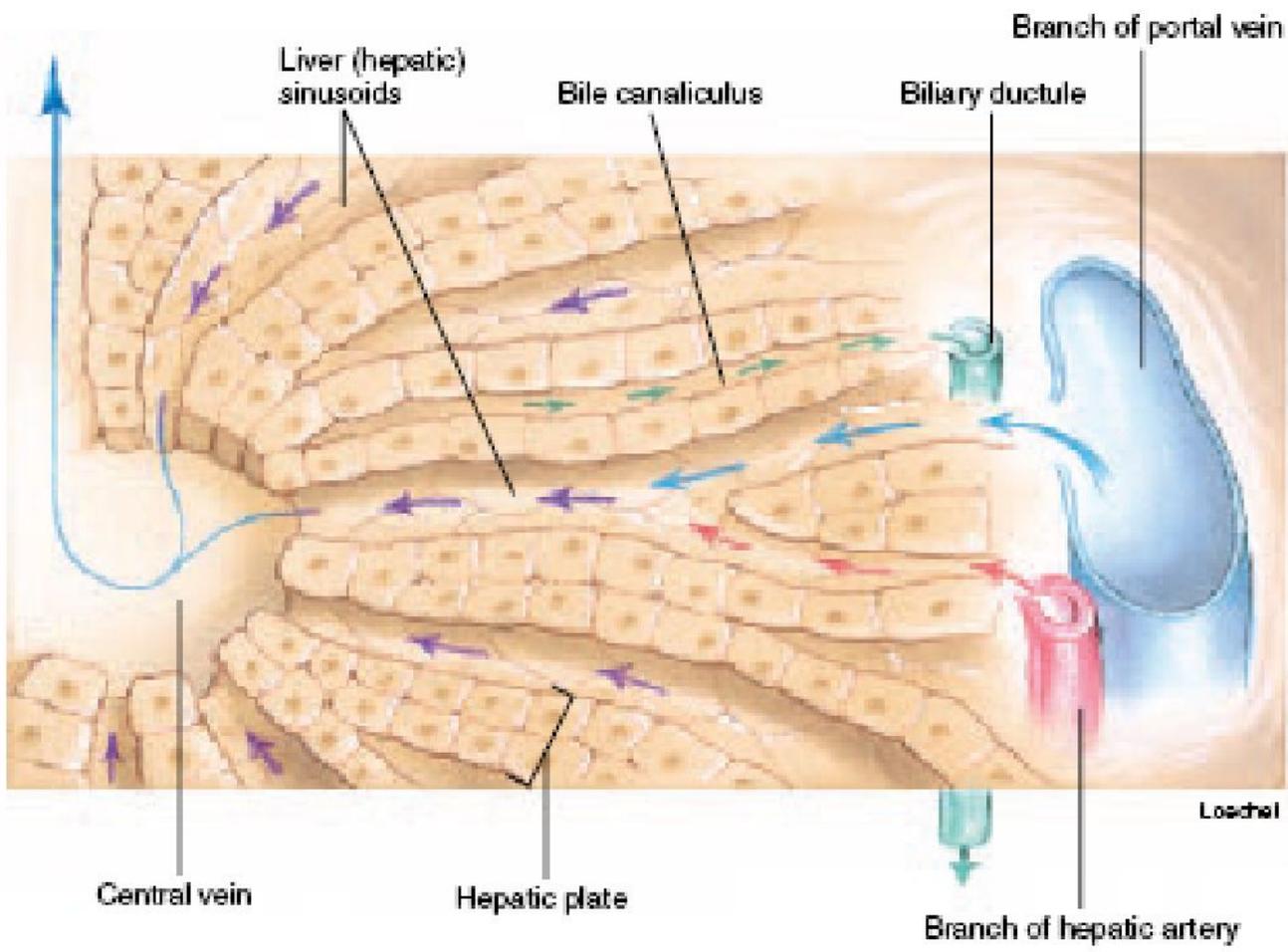

Корозійний препарат та фотографія рентгенограми
печінкових протоків доц. М.Г. Лебединця

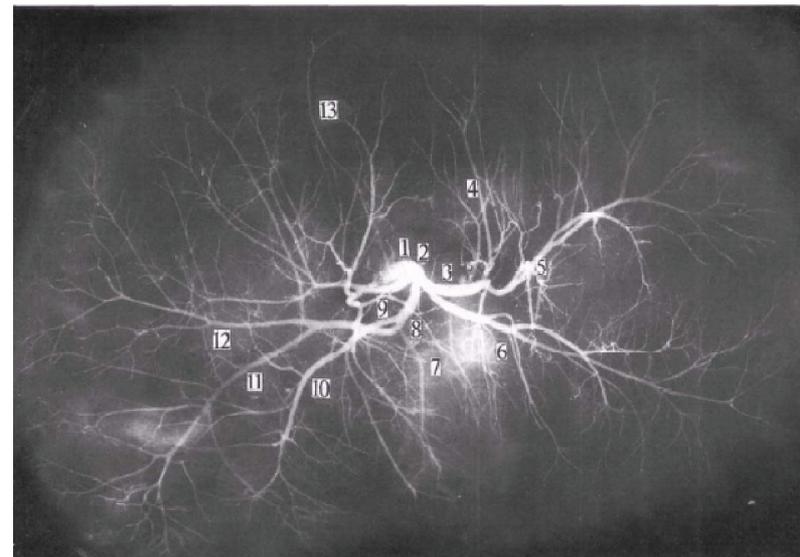

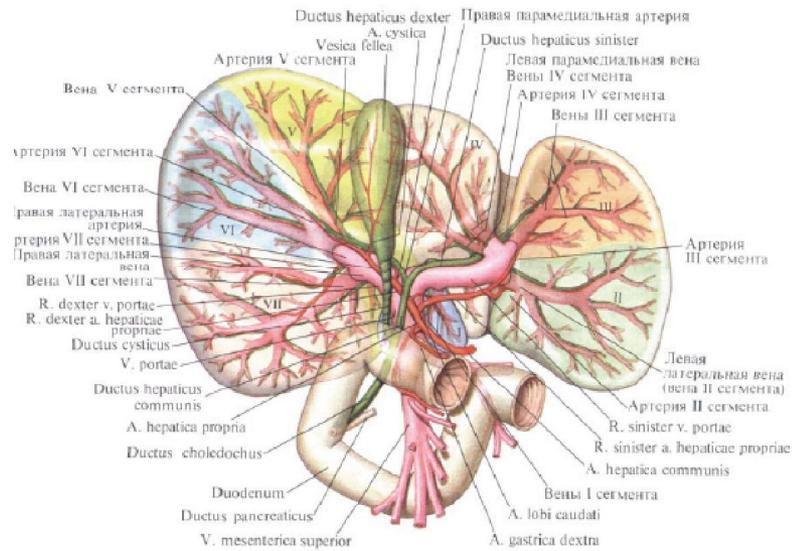

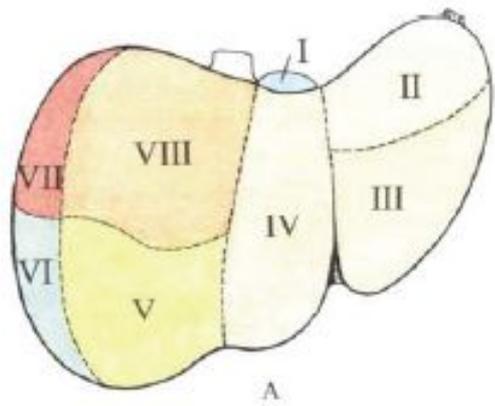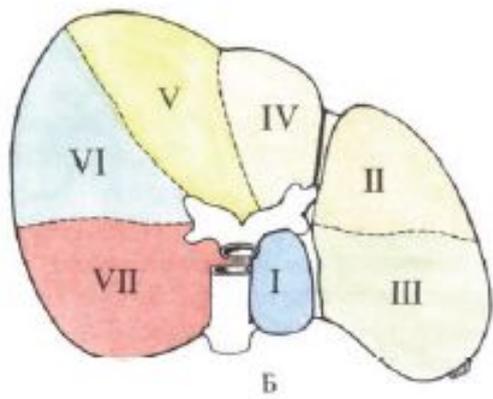

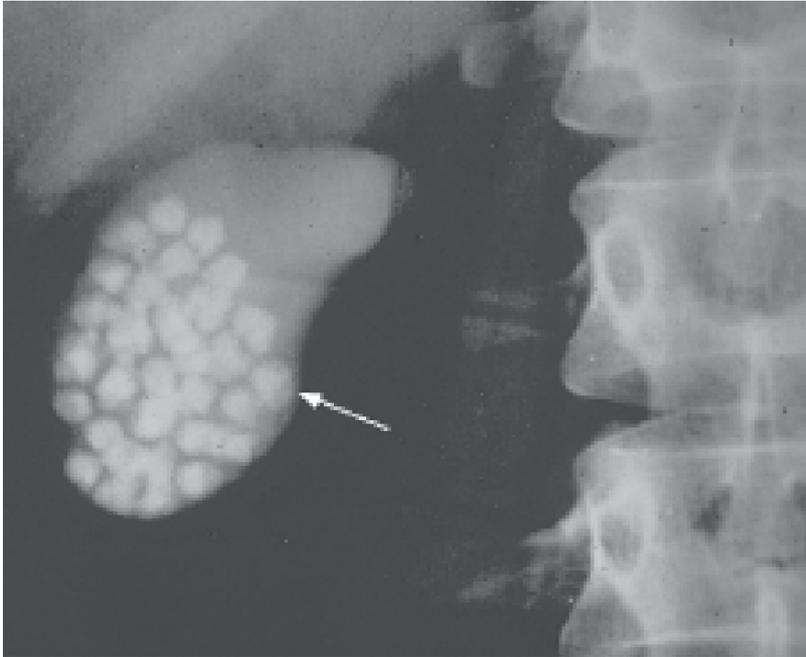

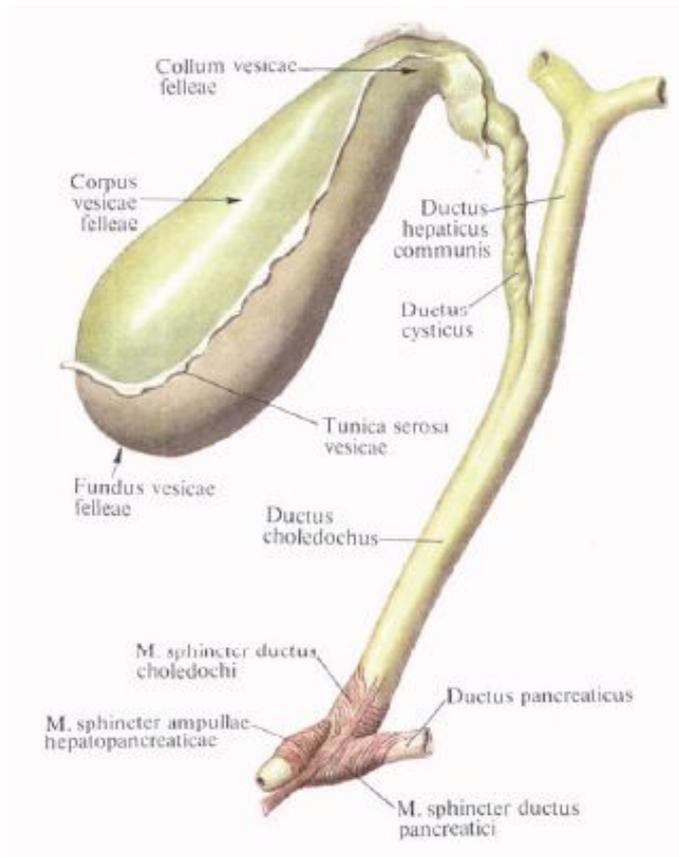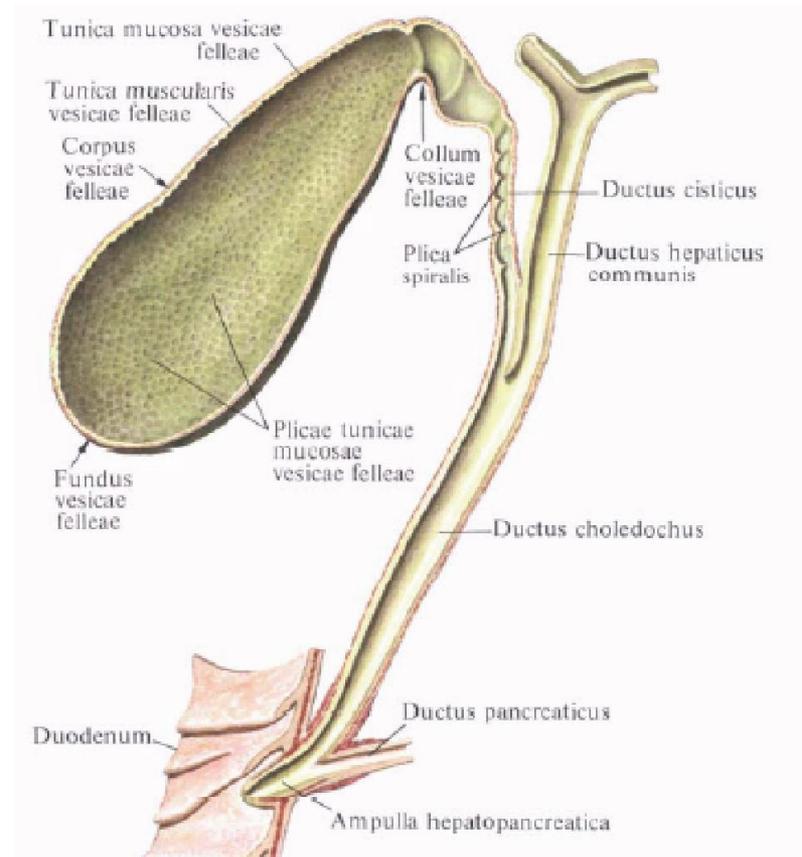

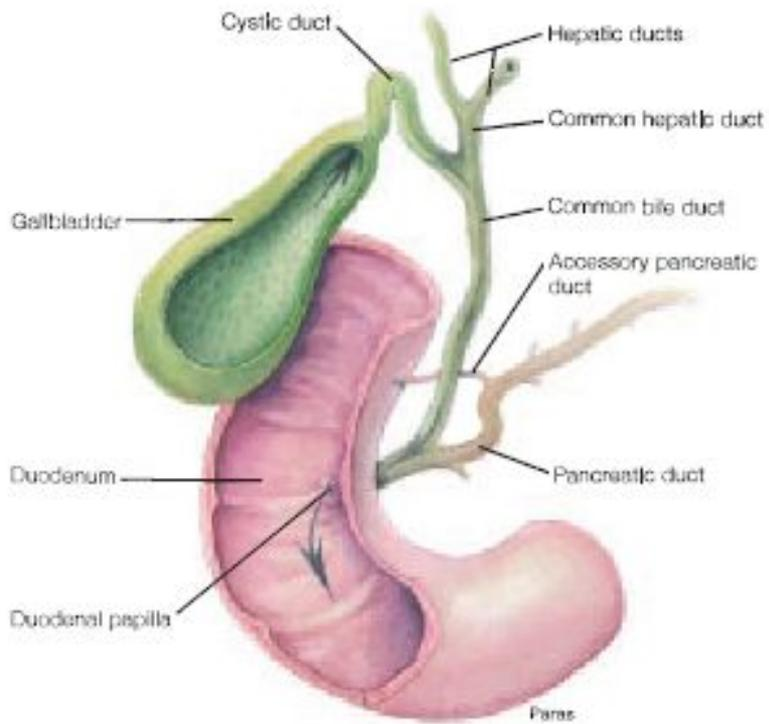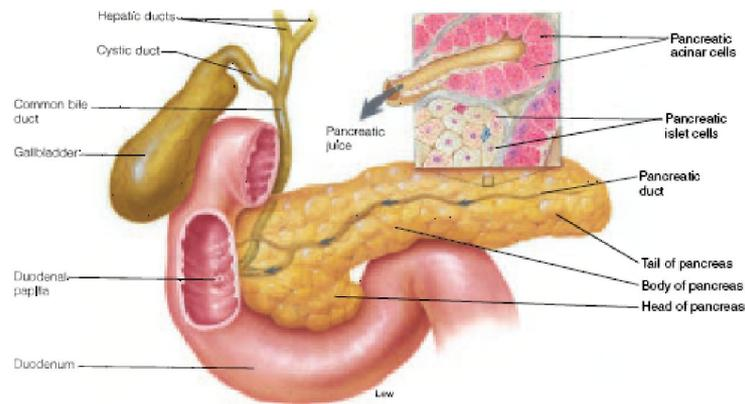

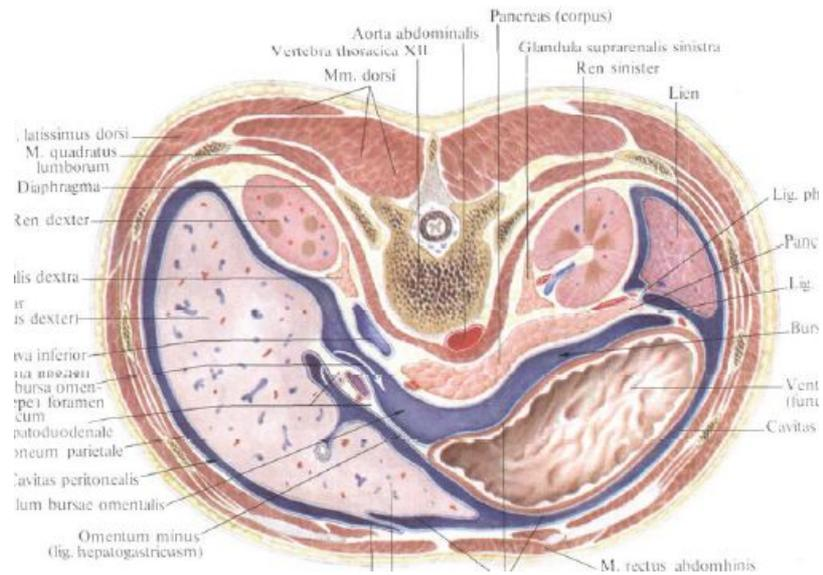

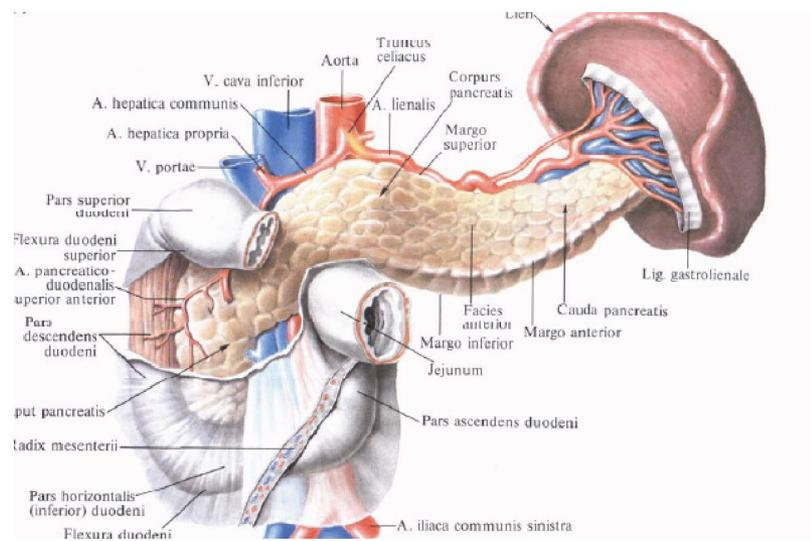

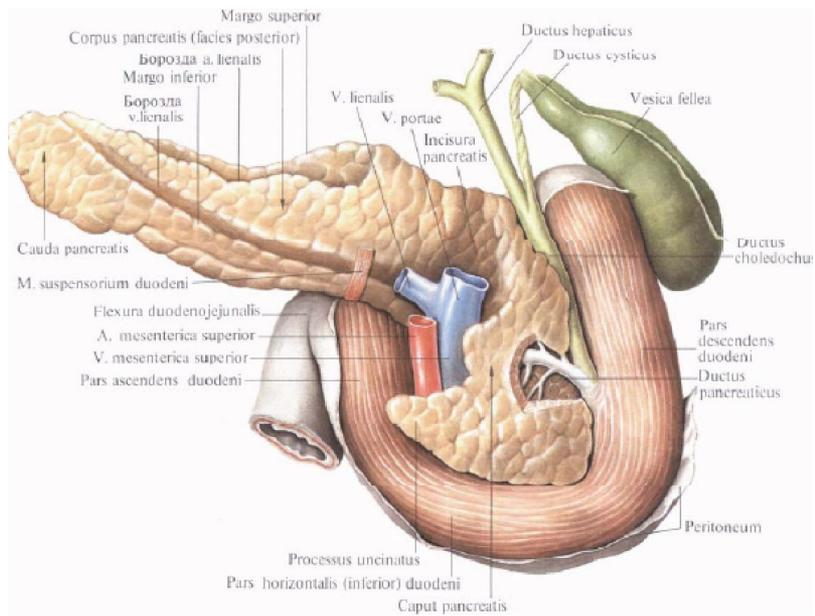

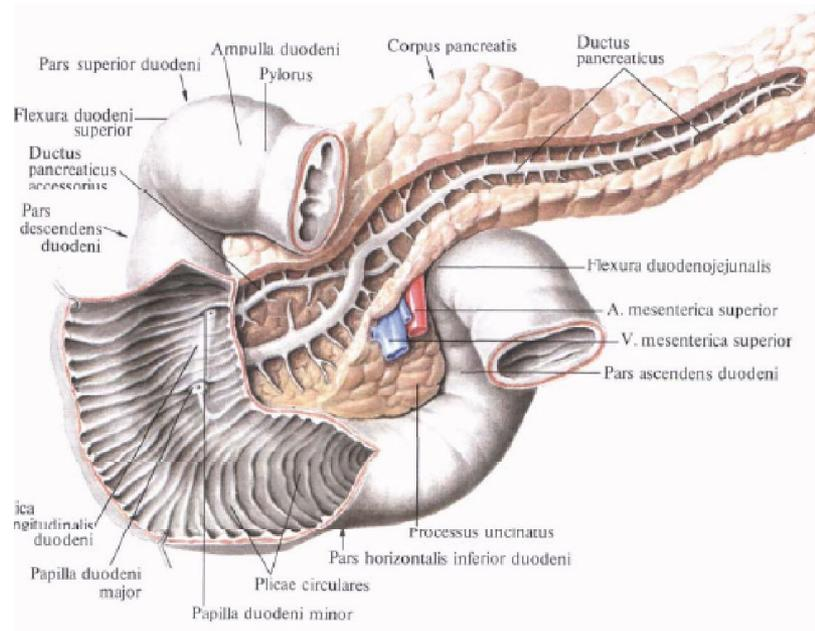

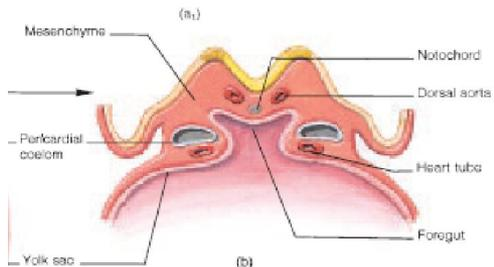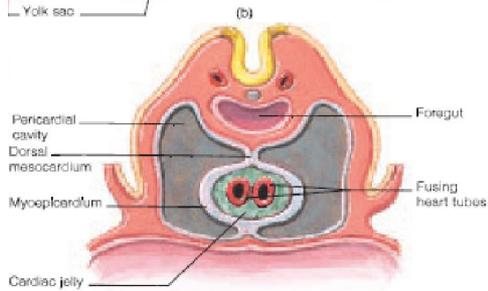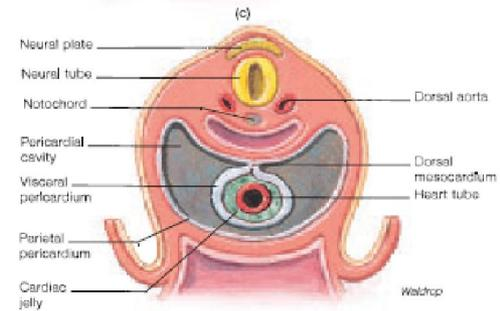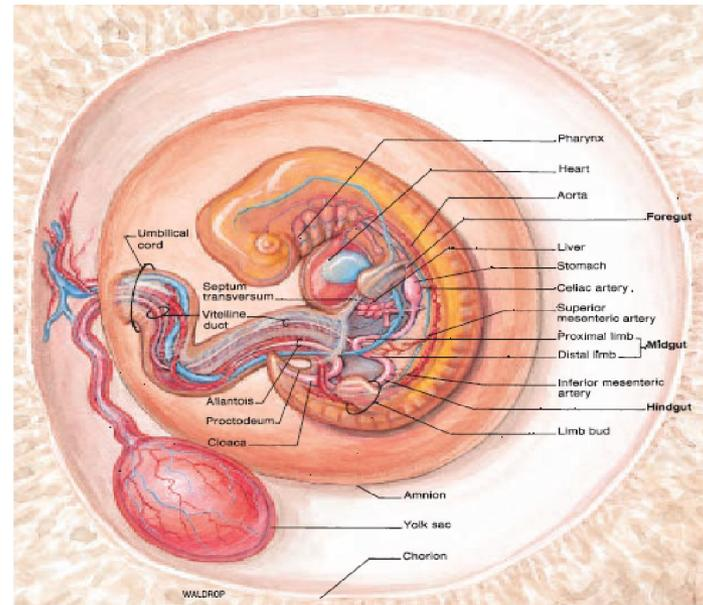

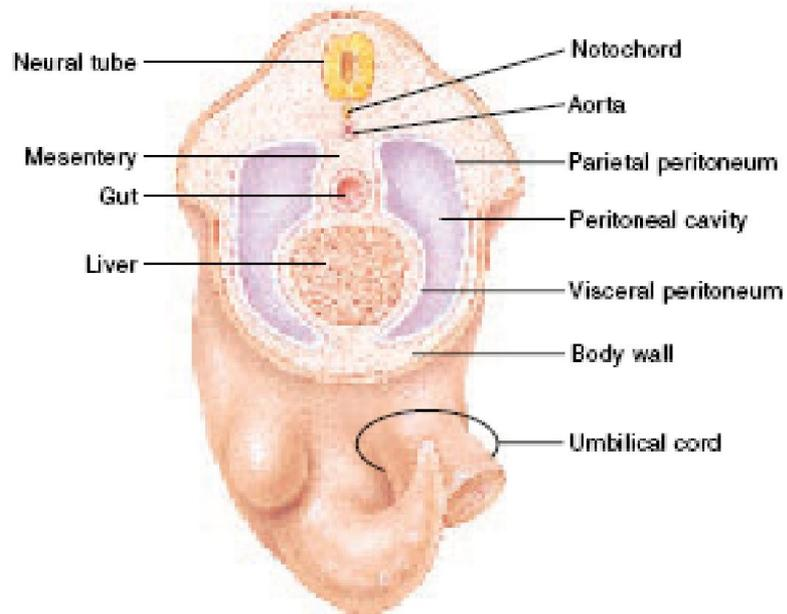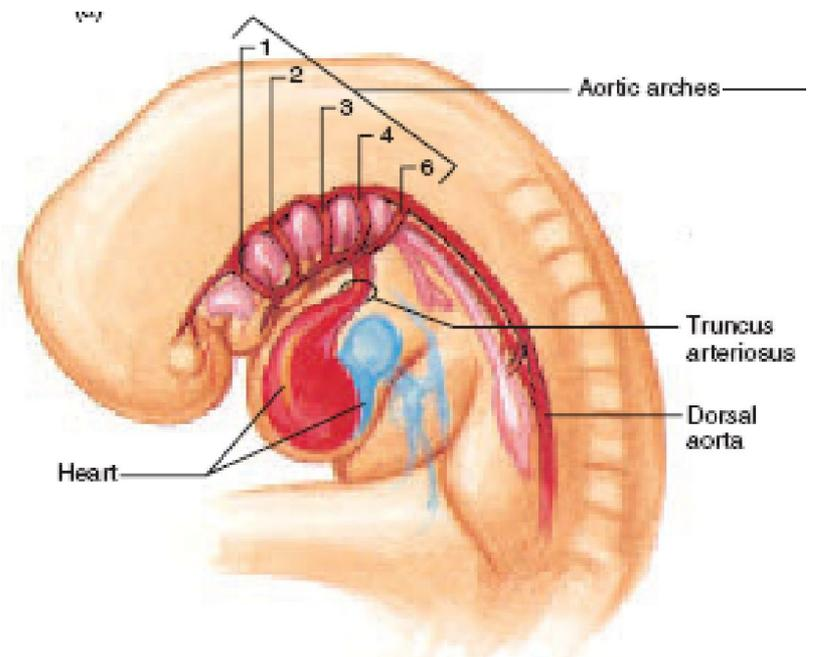

Похідні середньої та задньої кишки. Формування кишкової петлі

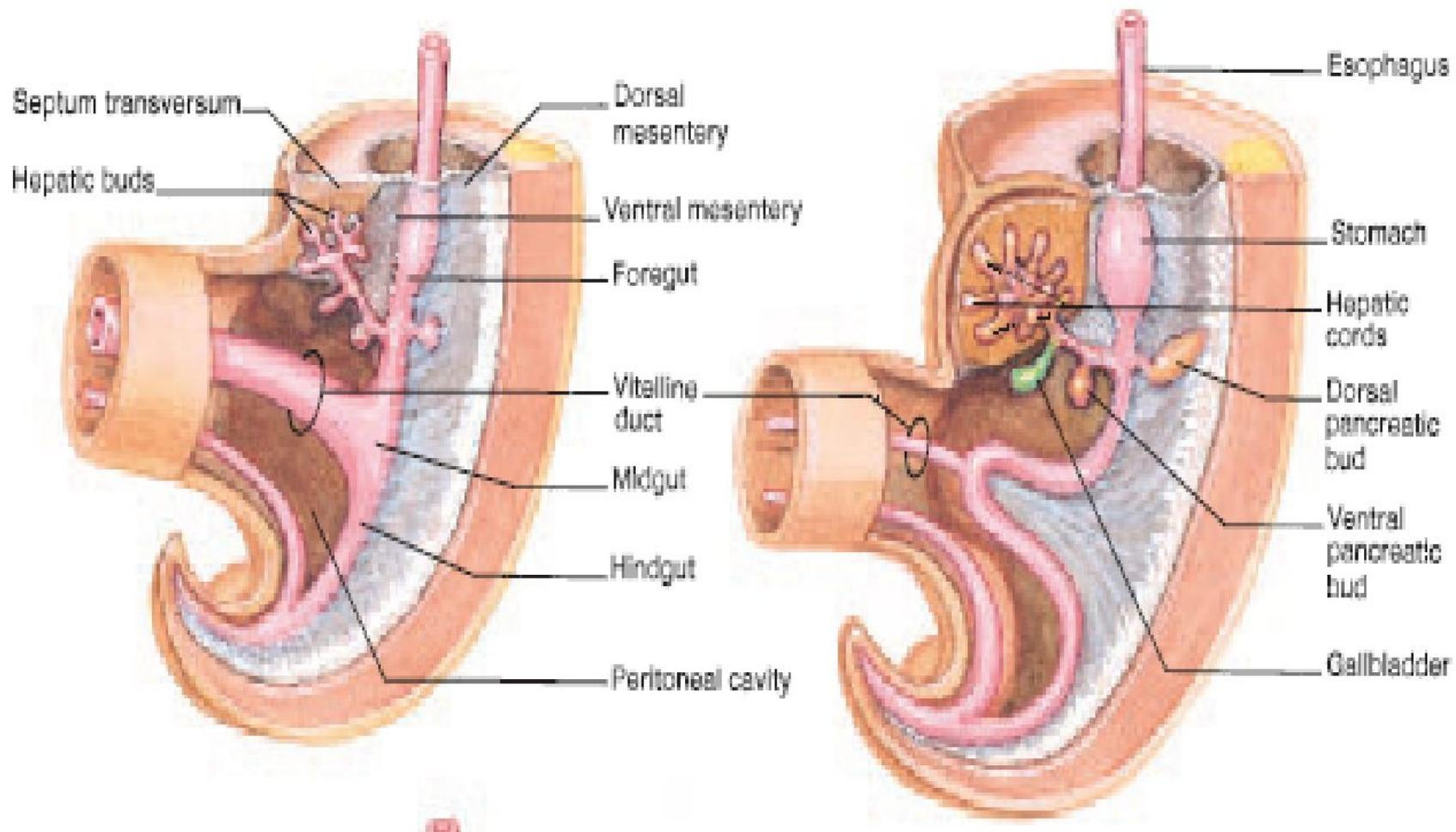

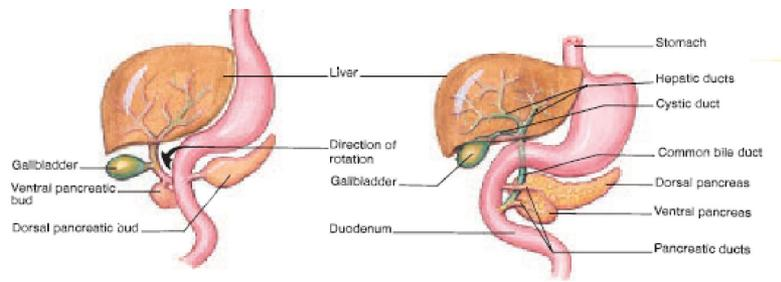

Розвиток печінки

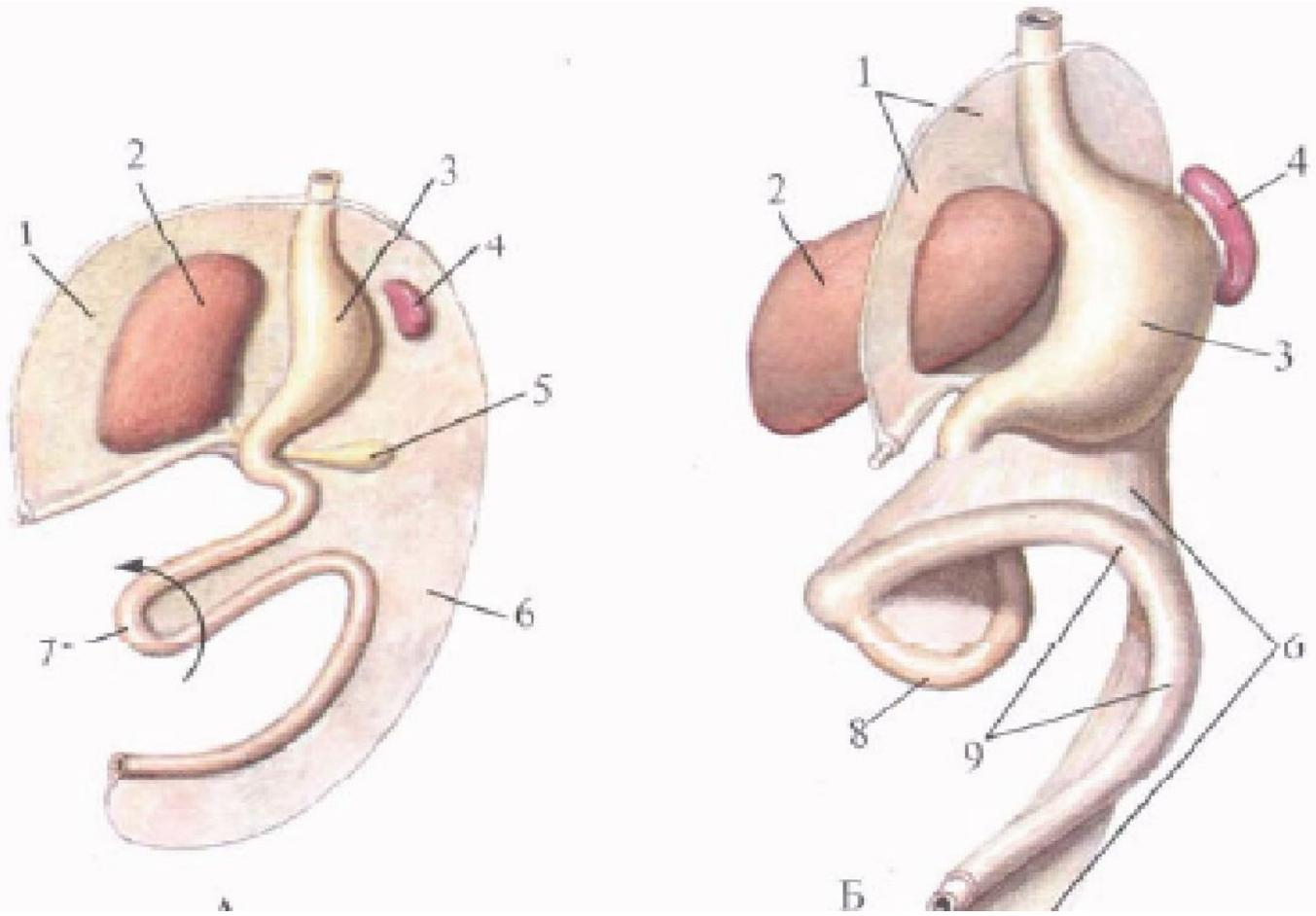

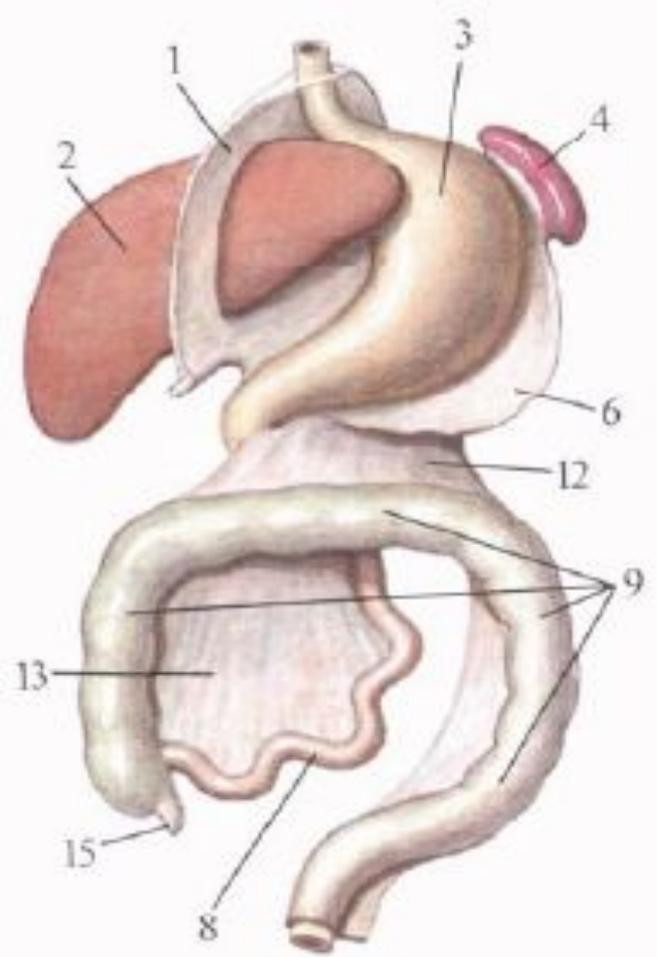

B

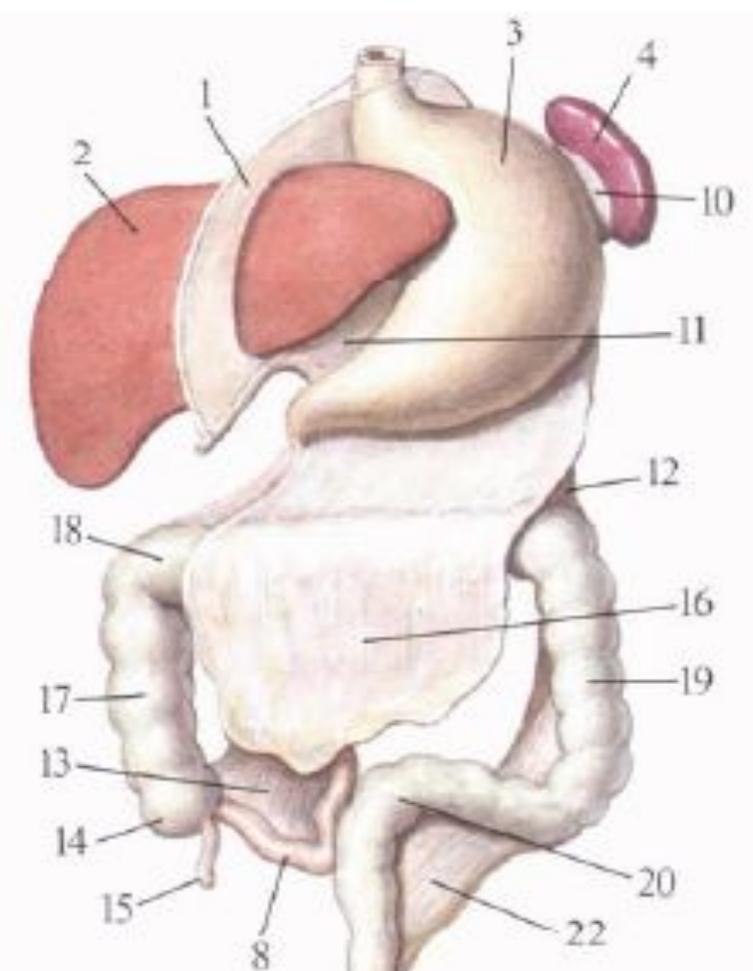

Г

